



Citation: Officer K, Pruvot M, Horwood P, Denk D, Warren K, Hul V, et al. (2020) Epidemiology and pathological progression of erythematous lip lesions in captive sun bears (*Helarctos malayanus*). PLoS ONE 15(12): e0243180. https://doi.org/10.1371/journal.pone.0243180

Editor: Kristin Mühldorfer, Leibniz Institute for Zoo and Wildlife Research (IZW), GERMANY

Received: June 25, 2020

Accepted: November 16, 2020

Published: December 1, 2020

Peer Review History: PLOS recognizes the benefits of transparency in the peer review process; therefore, we enable the publication of all of the content of peer review and author responses alongside final, published articles. The editorial history of this article is available here: https://doi.org/10.1371/journal.pone.0243180

Copyright: © 2020 Officer et al. This is an open access article distributed under the terms of the Creative Commons Attribution License, which permits unrestricted use, distribution, and reproduction in any medium, provided the original author and source are credited.

Data Availability Statement: All relevant data are within the manuscript and its <u>Supporting</u> information files.

RESEARCH ARTICLE

Epidemiology and pathological progression of erythematous lip lesions in captive sun bears (*Helarctos malayanus*)

Kirsty Officer 1,2*, Mathieu Pruvot 3, Paul Horwood 4⁴¹, Daniela Denk 5, Kris Warren², Vibol Hul⁴, Nhim Thy⁶, Nev Broadis 1¹¹, Philippe Dussart 4⁴¹, Bethany Jackson²

- 1 Free the Bears, Phnom Penh, Cambodia, 2 School of Veterinary Medicine, Murdoch University, Perth, Western Australia, Australia, 3 Health Program, Wildlife Conservation Society, Bronx, New York, United States of America, 4 Virology Unit, Institut Pasteur du Cambodge, Institut Pasteur International Network, Phnom Penh, Cambodia, 5 International Zoo Veterinary Group, Keighley, United Kingdom, 6 Forestry Administration, Ministry of Agriculture, Forestry and Fisheries, Phnom Penh, Cambodia
- ¤a Current address: College of Public Health, Medical and Veterinary Sciences, James Cook University, Townsville, Queensland. Australia
- ¤b Current address: Wildlife Conservation Society, Phnom Penh, Cambodia
- ¤c Current address: Institut Pasteur de Madagascar, Institut Pasteur International Network, Antananarivo, Madagascar
- * kirsty.officer@murdoch.edu.au

Abstract

This study investigates the occurrence of erythematous lip lesions in a captive sun bear population in Cambodia, including the progression of cheilitis to squamous cell carcinoma, and the presence of Ursid gammaherpesvirus 1. Visual assessment conducted in 2015 and 2016 recorded the prevalence and severity of lesions. Opportunistic sampling for disease testing was conducted on a subset of 39 sun bears, with histopathological examination of lip and tongue biopsies and PCR testing of oral swabs and tissue biopsies collected during health examinations. Lip lesions were similarly prevalent in 2015 (66.0%) and 2016 (68.3%). Degradation of lip lesion severity was seen between 2015 and 2016, and the odds of having lip lesions, having more severe lip lesions, and having lip lesion degradation over time, all increased with age. Cheilitis was found in all lip lesion biopsies, with histological confirmation of squamous cell carcinoma in 64.5% of cases. Single biopsies frequently showed progression from dysplasia to neoplasia. Eighteen of 31 sun bears (58.1%) had at least one sample positive for Ursid gammaherpesvirus 1. The virus was detected in sun bears with and without lip lesions, however due to case selection being strongly biased towards those showing lip lesions it was not possible to test for association between Ursid gammaherpesvirus 1 and lip squamous cell carcinoma. Given gammaherpesviruses can play a role in cancer development under certain conditions in other species, we believe further investigation into Ursid gammaherpesvirus 1 as one of a number of possible co-factors in the progression of lip lesions to squamous cell carcinoma is warranted. This study highlights the progressively neoplastic nature of this lip lesion syndrome in sun bears which has consequences for captive and re-release management. Similarly, the detection of Ursid gammaherpesvirus 1 should be considered in pre-release risk analyses, at least until data is available on the prevalence of the virus in wild sun bears.

Funding: Laboratory testing at the Institut Pasteur du Cambodge was supported by funding from the European Union under the INNOVATE programme, through the LACANET project (DCIASIE/2013/315-151). The funders had no role in study design, data collection and analysis, decision to publish, or preparation of the manuscript.

Competing interests: The authors have declared that no competing interests exist.

Introduction

The smallest of the extant bear species, the sun bear (*Helarctos malayanus*), primarily inhabits lowland forests in mainland Southeast Asia, Sumatra, and Borneo, and is threatened by habitat loss and hunting throughout its range [1]. Although infectious and non-infectious disease have been recognised as threats to wildlife elsewhere [2–5] there are no reports of disease in free-ranging sun bears, which may reflect the limited surveillance of this species in the wild. Reports of disease in captive sun bears can be found, including neoplasia [6–10], a small number of infectious disease reports [10–13], and, the focus of this study, progressive oral lesions [10]. Thus captive sun bears are an important source of health and disease data that ultimately may be applied to their wild counterparts, whether through risk analyses for future releases, or the provision of baseline data to inform study design for disease surveillance in wild sun bears.

Inflammation of the lips (cheilitis) has a range of reported causes in humans and other animals, including infectious, allergic, immune-mediated, climatic and contact irritant aetiologies, and can also be a manifestation of generalised skin or intra-oral conditions [14–16]. A substantial subset of human cheilitis cases are due to sun exposure and are considered premalignant lesions [17]. Of the infectious aetiologies, herpesviruses are associated with oral lesions in a number of species, including humans [18], macaques [19], reptiles including chelonians [20–23], northern sea otters (*Enhydra lutris kenyoni*) [24], elephants [25], and a captive fisher (*Martes pennant*) [26]. Certain herpes viruses (e.g. herpes simplex virus and Epstein-Barr virus) have been implicated in human oral squamous cell carcinoma (SCC) development [27], albeit their exact role in carcinogenesis may depend on additional co-factors. A key feature of the gammaherpesvirus sub-family is the capacity to induce lymphoproliferative diseases and other malignancies under certain conditions such as host immune compromise [28–32] through a variety of host cell manipulation mechanisms [33].

A novel gammaherpesvirus (Ursid gammaherpesvirus 1; UrHV-1) detected in four captive sun bears was first described by Lam et al. [10]. This newly identified herpesvirus was detected in oral SCC tissue samples, albeit the relationship between the virus and the neoplasia was unclear. More recently, closely related gammaherpesviruses were detected in tissues from free-ranging American black bears (*Ursus americanus*) with and without neurological signs [34]. Sequences of glycoprotein B and DNA polymerase genes from an ursid gammaherpesvirus strain (putatively designated as Ursid gammaherpesvirus 2) detected from a free-ranging Asiatic black bear (*Ursus thibetanus*) in Russia were added to the GenBank database in 2018 (MK089801).

Between 2011 and 2016, observation of progressive erythematous lesions on the lower lips of sun bears from a large captive rescue population in Cambodia led to the detection of SCC and UrHV-1 in a number of individuals. The progressive and potentially debilitating syndrome that follows has welfare and management implications for this large captive population. The potential for an infectious cause of the lesions would result in additional management challenges, as well as important future conservation considerations related to the risk of rereleasing infected individuals to the wild. To better understand the prevalence, risk factors, severity and progression of these lesions, a cross-sectional study was conducted in 2015–2016. We also used histopathology and molecular diagnostics to assess the syndrome in 39 individual sun bears, including the presence of UrHV-1 inclusive of any potential associations with SSC.

Materials and methods

Permits

Animal ethics approval was granted by Murdoch University (Permit No. IRMA2850/16). The animal sampling and subsequent analyses in this study were part of the routine

investigation of a clinical condition observed in the animal population. The investigation was conducted by veterinarians responsible for the health and well-being of the animals. No sampling occurred for experimental or purely research purposes; all sampling and testing was indicated with obtain further information about the clinical condition and to drive future efforts to combat its effects on the health of the animals. Permits for international transfer of tissues from a CITES Appendix 1 listed species were obtained for export from Cambodia (No. KH0747, No. KH1059) and import to the United Kingdom (No. 493660/01, No. 543658/01).

Location and population

This study was conducted at Phnom Tamao Wildlife Rescue Centre (PTWRC), Takeo Province, Cambodia (11°18'06.5"N, 104°48'04.7"E). As Cambodia's only government-owned rescue centre PTWRC receives any bears confiscated from the illegal wildlife trade and other exploitative activities. Currently, few options exist for re-release of bears in Cambodia with data lacking on suitable well-protected habitat, and habituation to humans and potential disease risks making it difficult to satisfy accepted guidelines for conservation-purposed release [35]. Consequently, PTWRC currently provides lifelong care to confiscated bears. In 2015, the population comprised 96 sun bears, 38 Asiatic black bears, and one Asiatic black bear x sun bear hybrid. In 2016, the number of sun bears rose to 100. No erythematous lip lesions were observed or previously reported in Asiatic black bears and they were excluded from the study. The hybrid bear [36] showed lesions, and thus was included as a sun bear, bringing the 2015 study population to 97, and to 101 at the 2016 observation period. In 2016, the sun bears ranged from 3 months to 24 years 10 months in age, and comprised 63 females and 38 males.

Lip lesion prevalence

In both 2015 and 2016 the presence and severity of lip lesions was assessed by visual examination of bears in their dens by one observer, and graded according to a standard scale developed for this study (Fig 1). For cases biopsied before 2015, severity of lip lesions was graded from photographs and clinical notes taken at the time of biopsy, using the same scale. Age and sex were available for each individual. Birth dates are determined by information gathered at the time of each bear's arrival, and are estimated if precise information is not available or known, as is often the case with poached and confiscated adult bears.

Case series

A sub-set of sun bears (n = 39) had samples collected opportunistically at health examinations between 2011–2016. Because the occurrence of lip lesions was a specific health concern requiring examination and investigation, the majority of sampled individuals had lip lesions. For these individuals, SCC and/or UrHV-1 status were available, based on histological evidence and polymerase chain reaction (PCR) testing.

Thirty-one sun bears had lip lesion biopsies taken for histological examination, with 12 sampled in 2011, and 23 sampled in 2015/16, inclusive of four individuals sampled in both years. PCR to detect UrHV-1 DNA was performed on samples from 31 individual sun bears during 2015/16. This is not the same sub-set for which lip lesion biopsy histology was available, however both PCR and histology results were available for 23 individuals. Eight sun bears had histology only, and another eight had PCR only, bringing the total number of sun bears included in the case series to 39.

GRADE LIP LESION GRADE CRITERIA

РНОТО

No visible erythematous lesions anywhere on the skin of the lower lips



Focal to multifocal erythematous to erosive-ulcerative lower lip lesions, well to moderately well demarcated, minimally coalescing, and not raised

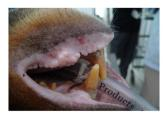

2 Multifocal to coalescing or focally extensive erythematous to erosive-ulcerative lower lip lesions. May be raised or nodular but with <1cm diameter. Less than 75% of the total area of the outer lower lip affected

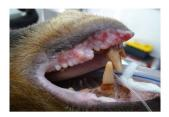

3 Multiple coalescing lesions to extensive diffuse erythema of the lower lips. Erosive-ulcerative, can be raised or have nodular masses >1cm diameter. Greater than 75% of the total area of the lower lips affected

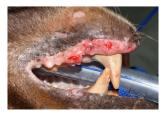

Fig 1. Sun bear ($Helarctos\ malayanus$) lip lesion severity grades.

https://doi.org/10.1371/journal.pone.0243180.g001

Sampling methods

Sun bears were immobilised via intra-muscular blow dart (Daninject, Australia) with medetomidine (Medetomidine, Troy Laboratories, New Zealand) and zolazepam/tiletamine (Zoletil, Virbac, Australia), administered at a dose rate of 0.0125mg/kg medetomidine and 1.25mg/kg zolazepam/tiletamine. After intubation, anaesthesia was maintained with isoflurane (Forane, Baxter Healthcare, USA) and oxygen delivered via a circle re-breathing circuit (CycloFlo, Burton's Medical Equipment, UK). Following the procedure, the medetomidine was reversed with atipamazole (Atipamazole, Troy Laboratories, New Zealand; 0.0625mg/kg), given intramuscularly.

Biopsies were taken from representative areas of lip epithelium, using a 4 to 6mm punch biopsy (Henry Schein, USA). At least one biopsy was placed into each of 10% neutral buffered formalin and viral transport medium (VTM). Biopsy sites were sutured with 3–0 absorbable suture material (Polysorb, Covidien, Ireland). In four cases biopsies were collected from

normal appearing lip skin. In 27 individuals a swab was taken from the oropharyngeal region using a sterile flock-tipped swab (HydraFlock, Puritan Diagnostics LLC, USA) and placed in VTM. Biopsies were opportunistically collected from obvious tongue and vulval lesions, and eight tonsil biopsies were collected. Meloxicam (0.2mg/kg) (Mobic, Boehringer-Ingelheim, USA) was given subcutaneously at the time of biopsy.

Histopathology

Formalin fixed samples were exported to the International Zoo Veterinary Group laboratory in the United Kingdom. Four biopsies were previously examined at the Animal Health Trust, United Kingdom, in 2012. Tissue sections were routinely processed and embedded in paraffin wax, sectioned at 4 to 6 μ m and stained with haematoxylin and eosin. Where necessary, additional special stains were applied, including Periodic Acid Schiff (PAS) reaction to evaluate the basement membrane, Toluidine blue stain for mast cell granules, and Gram stain for bacteria. Tissue sections were evaluated by a board-certified pathologist.

Virology

Samples in VTM were frozen at -20°C until transfer to the Institut Pasteur du Cambodge in Phnom Penh. Complete nucleic acids were extracted from biopsy samples using the DNeasy Blood and Tissue kit (Qiagen, Hilden, Germany), according to the manufacturer's instructions. A previously published pan-herpesvirus nested-PCR assay [37], targeting the DNA polymerase (pol) gene, was used to screen the extracted samples for herpesvirus DNA. Round 2 PCR products with a suspected positive amplicon were sent to a commercial provider (Macrogen, Seoul, Republic of Korea) for Sanger capillary sequencing. Contiguous nucleotide sequences were assembled and edited, followed by multiple sequence alignment using Geneious R9 Version 9.1.3. Phylogenetic analyses were conducted on herpesvirus sequences using MEGA X Version 10.05, including selected sequences sourced from the GenBank Database.

Statistical methods

Lesion observations from 2015 and 2016 were used to calculate the prevalence of lip lesions in the bear population, and a paired Wilcoxon rank sum test was used to test a change in score between the two observation occasions. To investigate the relationship between the dichotomous outcome of lip lesion presence, and sex or age, we used logistic regression. For associations between lip lesion severity grades and sex or age, an ordinal logistic regression was used. The association of these same variables with the score change between 2015 and 2016 was assessed with a mixed effect ordinal logistic regression using R package ordinal [38] with individual bear identification as random effect, and observation occasion, age, and sex as fixed effects. Since the biological sample collection was biased toward bears showing lip lesions, testing for association between UrHV-1 and the presence of lip lesions was not possible. However, on the subset of bears that had both UrHV-1 PCR testing and lesion scores, the association between lesion presence and grade, and UrHV-1 detection was tested using an ordinal logistic regression. The potential association between UrHV-1 detection and score degradation was assessed using the mixed-effect ordinal logistic regression described above.

Results

Lip lesion prevalence and risk factors

The overall prevalence of erythematous lip lesions in sun bears was similar between 2015 (64/97, 66.0%) and 2016 (69/101, 68.3%) (Table 1). However, on average, degradation of severity

Lip lesion grade	2015	2016 32/101 (31.7%)			
Grade 0 (no lesions)	33/97 (34%)				
Grade 1	23/97 (23.7%)	10/101 (9.9%)			
Grade 2	27/97 (27.8%)	33/101 (32.7%)			
Grade 3	14/97 (14.4%)	26/101 (25.7%)			
Lip lesion any grade	64/97 (66%)	69/101 (68.3%)			

Table 1. Observed lip lesion prevalence in sun bears (*Helarctos malayanus*) at a Cambodian rescue centre in 2015 and 2016, including severity grades.

https://doi.org/10.1371/journal.pone.0243180.t001

grades was observed between the two observation periods (Wilcoxon paired rank test, V = 48, p<0.0001).

In 2016, the youngest sun bear affected was 3.3 years old and the median age of sun bears affected was 11.9 years. The odds of having lip lesions were increased in older sun bears (OR = 1.5, 95%CI: 1.5-2.6), likewise older bears had increased odds of higher-grade lip lesions (OR = 1.25, 95%CI: 1.17-1.36). Increasing age was also associated with the risk of score degradation between 2015 and 2016 in a mixed effect ordinal logistic regression (OR = 2.04, 95%CI: 1.48-2.81). However sex was not associated with either the presence of lip lesions (OR = 0.7, 95%CI: 0.3-1.6) nor lip lesion severity (OR = 0.92, 95%CI: 0.42-2.03).

Case series

Histopathology. Four of 31 sun bears had repeat biopsies for histopathology, bringing the total number of biopsy cases examined to 35 (Table 2). Every lip section examined had evidence of cheilitis (Fig 2A). A total of 20/31 sun bears (64.5%) had lip SCC confirmed on at least one biopsy, and the age range of sun bears with histological evidence of SCC was 8–20 years. Epithelial changes in the lip tissue ranged from hyperplasia in all cases (n = 35) to epithelial dysplasia (n = 12) (Fig 2B) to frank SCC. Progression of dysplastic changes to SCC in the same biopsy was seen in 7/20 (35.0%) of SCC cases (Fig 2C). Dyskeratotic changes could extend throughout the full thickness of the epidermis. SCC was diagnosed if there was evidence of basement membrane breach and was frequently associated with keratin pearl formation and high mitotic rates (Fig 2C and 2D). Ulceration of the SCCs was a consistent feature, along with inflammation dominated by mononuclear cells with frequent eosinophil and suspected mast cell contribution.

Four cases had lip biopsies taken in 2011 and 2015, and both biopsies were examined as part of this study. Initial biopsies from two of these cases (CR036 and CR038) showed chronic hyperplastic and ulcerative/erosive cheilitis, whereas SCC was seen in the subsequent biopsies. The other two cases (CR026 and CR031) initially had changes consistent with SCC not visible in subsequent biopsies.

Six of nine tongue biopsies submitted for histology showed hyperplastic glossitis, one showed mild multifocal chronic mononuclear perivascular myositis, and two (CR080; CR129) presented as SCC. In one case (CR080), neoplastic epithelial cells were present in all sections of the tongue, and neoplastic islands did not appear to arise from or correspond with the surface epithelium, possibly indicating lingual metastases, although a primary lingual SCC could not be ruled out (Fig 2D).

No infectious pathogen was detected in any of the samples on histological examination with the exception of superficial bacterial colonisation in a small number of animals, which was considered to be secondary to surface erosion.

Molecular analyses. Thirty-one sun bears were screened using PCR for UrHV-1 status (Table 2). Twenty-five of those had visible lip lesions; six did not (lip lesion grade 0).

Table 2. Combined available results of lip histology and Ursid gammaherpesvirus 1 PCR for 39 sun bears (*Helarctos malayanus*) at a Cambodian rescue centre from 2011–2016.

Sun bear ID	Age (y)	Lip lesion grade	Lip histology	UrHV-1 any sample	UrHV-1 positive sites	UrHV-1 negative sites
CR023	17	3	СН	+	lip lesion (2), vulva	oral swab
CR026	14	3	SCC (2011)			
	18	3	(2015)	-		lip lesion (2), oral swab
CR028	16	3	SCC	+	oral swab	lip lesion
CR030	18	2	SCC	+	lip lesion, tongue lesion	oral swab
CR031 15	15	3	SCC (2011)^			
	19	3	CH (2015)	+	lip lesion, tongue lesion	lip lesion, oral swab
CR036 15	15	3	CH (2011)			
	19	3	SCC (2015)	+	lip lesion, oral swab, tongue lesion, tonsil	lip lesion
CR038	9	2	CH (2011)			
	13	2	SCC (2015)	+	tongue lesion	lip lesion (2), oral swab
CR042	20	2	SCC (2011)^	-		lip lesion, oral swab
CR044	20	2	СН	+	lip lesion	-
CR046	15	2	SCC	-		lip lesion, oral swab
CR047	13	2	СН	-		lip lesion, normal lip, oral swab, tonsil
CR053	20	1	СН	-		lip lesion (2), oral swab
CR065	11	3	SCC	+	lip lesion (2), tongue lesion	oral swab
CR070	17	2	SCC	-		lip lesion (2), oral swab
CR077	10	3	SCC	-		lip lesion (2), oral swab
CR080	10	3	SCC	+	lip lesion	lip lesion, oral swab
CR093	14	2	SCC	+	lip lesion (2)	oral swab
CR104	9	2	SCC	+	lip lesion	
CR105	10	3	SCC	+	tongue lesion	lip lesion (2)
CR108	13	3	SCC	+	lip lesion	lip lesion, oral swab
CR129	13	3	SCC	+	tonsil, oral swab	lip lesion, tongue lesion
CR139	11	1	СН	-		lip lesion, oral swab
CR074	11	2	СН	-		lip lesion, normal lip, oral swab
CR006	17	3	CH^	ND		
CR021	17	3	CH^	ND		
CR024	14	3	СН	ND		
CR050	9	3	СН	ND		
CR058	11	3	SCC	ND		
CR095	6	2	СН	ND		
CR102	8	2	SCC	ND		
CR103	10	2	SCC	ND		
CR084	11	2	ND	-	-	lip lesion, oral swab, tonsil
CR130	12	0	ND	+	tonsil	normal lip, oral swab
CR131	8	0	ND	-	-	normal lip, oral swab, tonsil
CR141	7	1	ND	_	-	oral swab
CR151	5	0	ND	+	vulva	
CR154	6	0	ND	+	tonsil	oral swab
CR155	5	0	ND	+	tonsil	oral swab
CR162	4	0	ND	_	-	oral swab

[^]histology performed at the Animal Health Trust.

 $CH = cheilitis; SCC = squamous \ cell \ carcinoma; + = PCR \ positive; - = PCR \ negative; ND = not \ done.$

https://doi.org/10.1371/journal.pone.0243180.t002

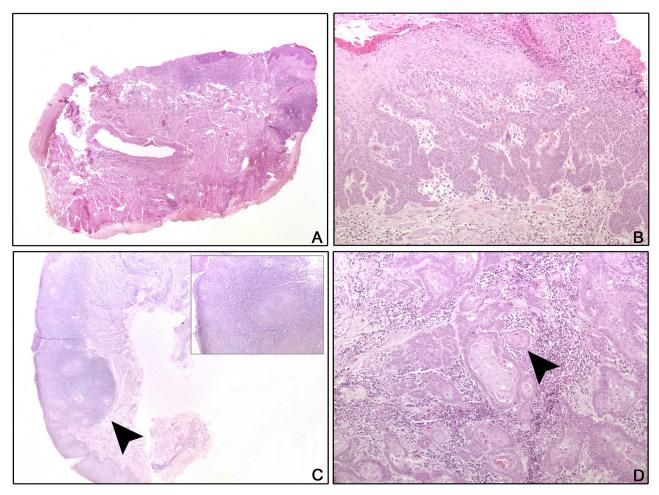

Fig 2. Histology of lip and tongue lesions from sun bears (*Helarctos malayanus*). A: CR036 (2011), Lip, H&E, x2: Chronic ulcerative and mildly hyperplastic cheilitis. B: CR026, Lip, H&E, x10: Epithelial hyperplasia and dysplasia with superficial ulceration and inflammation. C: CR036 (2015), Lip, PAS, x2, inset x10: Islands of neoplastic epithelial cells (arrow head) breach the basement membrane (squamous cell carcinoma) and are associated with chronic inflammation. D: CR080, Tongue, H&E, x10: The tongue is widely effaced by cords, trabeculae, and nests of neoplastic squamoid epithelial cells. Keratin pearls are present (arrow head) and the desmoplastic stroma is inflamed.

https://doi.org/10.1371/journal.pone.0243180.g002

Combinations of six different sample types were available for testing, including lip lesion biopsy (n = 24), oral swab (n = 27), tongue lesion biopsy (n = 7), tonsil biopsy (n = 8), normal lip biopsy (n = 4), and vulval lesion biopsy (n = 2). Eighteen sun bears (58.1%) had at least one sample positive for UrHV-1.

Of the sun bears with lip lesion tissue biopsied and tested (n = 24), 10/24 (41.7%) were positive for UrHV-1 using PCR on lip lesion tissue. In an ordinal logistic regression adjusting for age, UrHV-1-positive bears had higher lip lesion scores, but the OR confidence interval included 1 (OR = 3.8, 95% CI: 0.98–16.3, p = 0.06). There was no association between the UrHV-1 status and the degradation of lip lesion scores in a mixed effect ordinal logistic regression.

Of the 27 oral swabs collected from sun bears with and without lip lesions, three (11.1%) were positive for UrHV-1 DNA on PCR and were all from sun bears with lip lesions. Four sun bears had biopsies of normal lip tested and two had swabs of lip surface tested; none were positive for UrHV-1 using PCR. Six out of seven tongue lesion samples were positive for UrHV-1. Five out of eight sun bears with tonsil tissue tested by PCR were positive for UrHV-1 DNA,

although only two of the positives (CR036, CR129) had lip lesions. Two sun bears had vulval lesion tissue test positive to UrHV-1. One of these sun bears (CR023) also had lip lesions and tested positive to UrHV-1 on lip lesion biopsy, but her oral swab was negative.

For thirteen sun bears there were two lip lesion biopsies available for duplicate PCR screening. Six of the 13 were negative on both biopsies, three were positive on both, and four were positive on one but negative on the other.

When considering sample type from the 18 sun bears with at least one sample positive for UrHV-1 on PCR, the likelihood of detection varied. Thus, UrHV-1 was detected in 13/22 lip biopsies (59.1%), 3/14 (21.4%) oral swabs, 6/7 (85.7%) tongue lesion biopsies, 5/5 (100%) tonsil biopsies, and 2/2 (100%) vulval biopsies.

Both UrHV-1 and lip SCC status were available for 23 sun bears (Table 2). Of these, 17/23 (73.9%) were diagnosed with lip SCC on at least one biopsy, and of those 12/17 (70.6%) also had a positive UrHV-1 result on PCR including eight (47%) on lip biopsy samples. Two of the 23 individuals (CR023, CR044) were positive for UrHV-1 on lip lesion biopsy but did not have SCC on histology of lip lesion biopsies.

UrHV-1 phylogenetics. Sequence analysis of the Round 2 PCR amplicons from the panherpesvirus nested-PCR assay revealed that UrHV-1 DNA was amplified from the positive biopsy samples. All of the UrHV-1 pol gene sequences generated from the sun bears (n = 16) were identical (GenBank accession no. MN685118 to MN685133). The highest sequence identity was observed with the UrHV-1 strains detected in sun bears from zoos in the USA (JX220982) [10], from an Asiatic black bear in Russia (MK089801; unpublished) and from free-ranging black bears in the USA [39] (Fig 3). Phylogenetic analysis suggested UrHV-1 is a

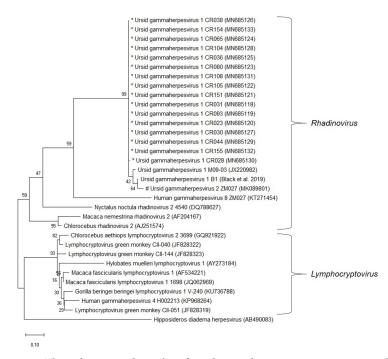

Fig 3. The evolutionary relationship of Ursid gammaherpesvirus 1 strains compared to representative gammaherpesviruses based on partial DNA polymerase (pol) gene sequences. The tree was built using the Maximum Likelihood method based on the Tamura 3-parameter model to compute the evolutionary distances. The percentage of replicate trees in which the associated taxa clustered together in the bootstrap test (500 replicates) are shown next to the branches. Evolutionary analyses were conducted in MEGA X (version 10.1.1). * sequences were generated in this study. # As designated by Troyer et al (GeneBank accession: MK089801). However, further sequence data is needed to confirm the designation of a distinct viral species.

https://doi.org/10.1371/journal.pone.0243180.g003

member of the subfamily *Gammaherpesvirinae* and in the genus *Rhadinovirus* as previously established.

Discussion

This study describes the prevalence and histological features of erythematous lip lesions in a captive sun bear population in Cambodia, including data on concurrent infection with a herpesvirus. Phylogenetic analysis, based on the pol gene, supported the classification of this herpesvirus as UrHV-1 in the *Gammherpesviridae* sub family and the *Rhadinovirus* genus, and showed close alignment with other published ursid gammaherpesviruses. Erythematous lip lesions were common in this sun bear population, with a prevalence of 68.3% in 2016, and the presence and severity of lip lesions were significantly associated with increasing age. In addition, older bears were more likely to have a degradation of their lesion scores between the two observation dates. Owing to a biased study population, we were unable to infer a statistical association between UrHV-1 and observed SCCs or lip lesions, however given the biologically plausible links between the virus and neoplastic disease, we recommend this forms a focus for future study design.

Histological examination of lip lesion tissue in the current study revealed cheilitis and hyperplasia in all cases, with progression to SCC in 64.5% of cases. There was frequent histological evidence of progression from dysplasia to SCC in the same section (Fig 2C), suggesting lip lesions are part of a syndrome that progresses to SCC, either inevitably or in the presence of certain co-factors. Chronic inflammatory changes can predispose tissue to neoplasia [5], with SCCs in other species described as developing on a background of inflammation [40–42]. The histological evidence in this study suggests inflammatory change is a significant predisposing factor to lip SCC development. The cause of the underlying lip inflammation is yet to be clarified, however potential causal factors for cheilitis in other species include herpesvirus infection [18,43], UV-induced damage [44], and allergic reaction [45,46]. Future research should aim to incorporate these variables into the study design where possible.

In this study, 70.6% of sun bears with lip SCC had UrHV-1 detected in any sample, including lip lesion biopsy, vulval lesion biopsy, tongue lesion biopsy, tonsil biopsy, and oropharyngeal swab. However, the selection of a subset of sun bears for examination, sampling, and UrHV-1 testing was strongly biased towards those showing lip lesions. As a result, we were not able to reliably assess the association between UrHV-1 infection and lip lesion or SCC development. Similarly, Lam et al [10] found UrHV-1 in 4/5 (80%) of cases of oral SCC, but did not present results on healthy individuals. Additional opportunistic sampling of apparently healthy populations should be pursued to improve our understanding of the association between UrHV-1 and sun bear lip lesions or SCC, and whether the virus is ubiquitous in sun bears. Importantly, while we focussed on detection of UrHV-1 in lip lesion tissue, our results show that the virus is detectable on oral swabs and in vulval and tonsillar tissue from sun bears without lip lesions. This highlights the potential for non-invasive sampling of healthy populations, particularly if the sensitivity of virus detection testing can be increased, and ideally paired with serological test development.

A defining property of gammaherpesviruses is the ability to cause cancer, facilitated by certain co-factors [29,47,48], confirming the biological plausibility of UrHV-1 induced SCC in sun bears. Yet the identification of UrHV-1 from lip SCC tissue was inconsistent, with only 47% of lip SCC biopsies testing positive for UrHV-1. Consideration should be given to a "hitand-run" mechanism, where viral DNA responsible for initiating transformation of cells may no longer be detectable in tumour tissues, as has been hypothesised for the role played by gammaherpesviruses in some human tumours [28]. Likewise, the sensitivity of PCR testing and/or

the biopsy site selection might have affected results. This is evidenced by the discordant UrHV-1 PCR results for four sun bears that had duplicate lip lesion biopsies taken on the same day and tested separately, and the relatively low proportion (59.1%) of UrHV-1 positive lip lesion biopsies from sun bears that were positive on any sample. Development of a real-time PCR assay to improve sensitivity may increase virus detection rates. Serial screening of individuals utilising multiple samples from a range of sites could also improve sensitivity of detection and guide the development of an effective sampling strategy to reliably detect UrHV-1 in infected sun bears. Similarly, it was surprising that two cases had lip SCC when punch biopsied in 2011 but biopsies in 2015 did not show neoplasia, possibly also reflecting the insensitivity of the biopsy sampling and virus detection methods used.

Describing the full genome of UrHV-1 is a priority to better define the role, if any, played by the virus in sun bear lip SCC. This will increase our understanding of the phylogeny, and possibly identify differences in genus-specific regions in the genome indicating the existence of multiple ursine gammaherpesviruses, with potential differences in pathogenicity [34]. Analysis of additional genome is necessary to enable in-situ hybridisation, the gold standard method for confirming the presence of virus in tumour cells [49]. Further, the full genome may clarify the oncogenic potential of the virus, for example by looking for the unique open reading frames found in other oncogenic gammaherpesviruses at the 5' end of the genome [29,50].

Latency is a hallmark property of herpesviruses, with complex modification of the host immune response allowing virus to persist virtually undetected in infected cells [51,52]. The specific cellular site of latency for UrHV-1 in sun bears, if this occurs, is not known. Virus detection in over half the tonsil samples tested (5/8; 62.5%) suggests this could be an important site for virus replication or latency, particularly given gammaherpesviruses are known to be highly lymphotrophic [29]. Although potentially a result of salivary contamination, the detection of UrHV-1 in vulval lesions was interesting given gammaherpesviruses have been found in association with genital lesions in other species including Eastern grey kangaroos (*Macropus giganteus*)[53], bottle-nosed dolphins (*Tursiops truncates*) [54], and California sea lions (*Zalophus californianus*) [55]. Ursid gammmaherpesvirus 1 was detected in 6/7 tongue lesions biopsied, although no sampling of normal tongues was carried out, and salivary contamination is possible. Further work, such as using immunohistochemistry to detect specific viral proteins, and using additional viral genome to design a real time PCR assay to increase test sensitivity, will help determine whether UrHV-1 is detectable in various tissues.

A major risk factor for the progression of actinic cheilitis to lip SCC in people is chronic dose-dependent exposure to solar radiation [56–58]. The outer lip, or vermillion in human anatomy, has a thinner epithelium, less keratin, and lower melanin content compared to skin, rendering it vulnerable to sun damage [57,59]. Solar radiation has also been implicated in reactivated herpes simplex virus 1 lip lesions in people due to local UV radiation induced immunosuppression [60,61]. The lower lips of the sun bear hang below the cover of the upper lips, and panting to dissipate heat further exposes the pale hairless skin to sunlight. The nature of outdoor enclosures means captive sun bears are likely exposed to more solar radiation than in the canopied forests of their natural habitat. The role of UV exposure in sun bear lip lesions could be explored through a prospective cohort study, with enclosure adaptations to reduce UV exposure in a group of bears with similar risk profiles. Additionally, the use of histological stains to indicate UV damage such as solar elastosis [62] will help infer the role played by sun exposure.

The presence of eosinophils and mast cell populations in histological examination of the sun bear lip lesions highlights a possible allergic aetiology. Allergy is a frequently reported cause of non-actinic cheilitis in humans [63]. While this warrants consideration, the individual determinants of allergic disease susceptibility [64] make it unlikely as a cause of such a

prevalent syndrome in this population. Furthermore, there are indications in the human literature that eosinophils and mast cells in fact play a role in the development of tumour angiogenesis in the progression of actinic cheilitis to lip SCC [65,66] which gives weight to a UV exposure rather than allergic aetiology.

Until data is available on the prevalence of UrHV-1 in wild sun bears, it remains unknown if captive conditions contribute to the spread of the virus and/or its role in lip lesions and their progression. As well enclosures being relatively sun exposed, rescue centres often have unavoidably high stocking rates, facilitating prolonged close contact and disease transmission. Additionally, wildlife species experience stress in captive environments and can develop persistent adrenocortical responses that may exert physiological effects on the immune system [67]. Reactivation of herpesviruses in immune–compromised individuals contributes to oral lesions in other species [19,52]. Compromised host immunity could also contribute to the transformation of lesions into SCC, with human transplant recipients on long-term immunosuppressive therapy having an up to 9-fold increase in premalignant and malignant lip lesions [68]. The relationship between host-immunity, UrHV-1 detection, and the progression and transformation of lip lesions warrants further exploration.

Conclusions

Together these preliminary descriptive data provide a strong basis to drive further research into the potential cause(s) of sun bear lip lesions, their progression to SCC, and the role, if any, played by UrHV-1 with or without other co-factors. Defining this syndrome further will allow better management of affected captive populations, through the development of prevention and treatment initiatives. Furthermore, there are important conservation implications for this threatened species, with the progressive nature of the syndrome likely to affect long-term health and therefore suitability of individuals for re-release programmes. The study highlights the opportunity afforded by large wildlife rescue collections to promote a better understanding of the veterinary health consequences of captivity, as well as to identify and address disease susceptibility in relatively understudied wildlife species in order to better assess potential health risks to wild populations.

Supporting information

S1 Dataset.

Acknowledgments

We thank the Forestry Administration of Cambodia and Free the Bears for their support of the veterinary programme at Phnom Tamao Wildlife Rescue Centre where this work was conducted. We thank the Animal Health Trust for performing the initial histological examination of four sun bear lip lesion biopsies in 2012.

Author Contributions

Conceptualization: Kirsty Officer, Nhim Thy, Nev Broadis, Bethany Jackson.

Data curation: Kirsty Officer, Vibol Hul.

Formal analysis: Kirsty Officer, Mathieu Pruvot, Paul Horwood, Bethany Jackson.

Funding acquisition: Mathieu Pruvot, Paul Horwood, Philippe Dussart.

Investigation: Kirsty Officer, Paul Horwood, Daniela Denk, Vibol Hul.

Methodology: Kirsty Officer, Mathieu Pruvot, Paul Horwood, Daniela Denk, Kris Warren, Bethany Jackson.

Project administration: Kirsty Officer, Nev Broadis.

Resources: Nhim Thy, Nev Broadis.

Supervision: Paul Horwood, Kris Warren, Nhim Thy, Philippe Dussart, Bethany Jackson.

Visualization: Kirsty Officer, Paul Horwood, Daniela Denk.

Writing - original draft: Kirsty Officer.

Writing – review & editing: Mathieu Pruvot, Paul Horwood, Daniela Denk, Kris Warren, Vibol Hul, Nev Broadis, Philippe Dussart, Bethany Jackson.

References

- Scotson L, Fredriksson G, Augeri D, Chea C, Ngoprasert D, Wong W. Helarctos malayanus (errata version published in 2018) [Internet]. IUCN Red List of Threatened Species. 2017. http://dx.doi.org/10.2305/IUCN.UK.2017-3.RLTS.T9760A45033547.en
- 2. Smith KF, Acevedo-Whitehouse K, Pedersen AB. The role of infectious diseases in biological conservation. Animal Conservation. 2009: 12:1–12.
- McCallum H. Disease and the dynamics of extinction. Philosophical Transactions of the Royal Society B: Biological Sciences. Royal Society; 2012; 367:2828–39. https://doi.org/10.1098/rstb.2012.0224 PMID: 22966138
- Cunningham AA, Daszak P, Wood JLN. One health, emerging infectious diseases and wildlife: Two
 decades of progress? Philosophical Transactions of the Royal Society B: Biological Sciences. Royal
 Society; 2017; 372:20160167. https://doi.org/10.1098/rstb.2016.0167 PMID: 28584175
- Pesavento PA, Agnew D, Keel MK, Woolard KD. Cancer in wildlife: patterns of emergence. Nature Reviews Cancer. Nature Publishing Group; 2018; 18:646–61. https://doi.org/10.1038/s41568-018-0045-0 PMID: 30116020
- Canfield P, Bellamy T, Blyde D, Hartley WJ, Reddacliff G, Spielman D. Pancreatic Lesions and Hepatobiliary Neoplasia in Captive Bears. Journal of Zoo and Wildlife Medicine. 1990; 21:471–5.
- Blake CN, Collins D. Captive ursids: results and selected findings of a multi-institutional study. American Association of Zoo Veterinarians Annual Conference. Milwaukee; 2012.
- Mylniczenko ND, Manharth AL, Ann Clayton L, Feinmehl R, Robbins M. Successful Treatment of Mandibular Squamous Cell Carcinoma in a Malayan Sun Bear (Helarctos malayanus). Journal of Zoo and Wildlife Medicine. 2005; 36:346–8. https://doi.org/10.1638/03-118.1 PMID: 17323584
- Chien YC, Lien CY, Guo JC, Chin SC, Chang YP, Liu CH. Meningothelial meningioma in a Malayan sun bear (Helarctos malayanus). Journal of Veterinary Diagnostic Investigation. 2013; 25:636–40. https:// doi.org/10.1177/1040638713499342 PMID: 23942899
- Lam L, Garner MM, Miller CL, Milne VE, Cook KA, Riggs G, et al. A novel gammaherpesvirus found in oral squamous cell carcinomas in sun bears (Helarctos malayanus). Journal of Veterinary Diagnostic Investigation. 2013; 25:99–106. https://doi.org/10.1177/1040638712472500 PMID: 23345273
- Groves MG. Giseofulvin treatment of Microsporum canis infection in Malayan sun bears (Helarctos malayanus). Journal of the American Veterinary Medical Association. 1969; 155:1090–2. PMID: 5388172
- Goodnight AL, Emanuelson K. Two cases of canine adenovirus type 1 infection in Malayan sunbears (Helarctos malayanus) at the Oakland Zoo, California. American Association of Zoo Veterinarians Annual Conference. Oakland; 2012.
- Officer K, Lan NT, Wicker L, Hoa NT, Weegenaar A, Robinson J, et al. Foot-and-mouth disease in Asiatic black bears (Ursus thibetanus). Journal of Veterinary Diagnostic Investigation. 2014; 26:705–13. https://doi.org/10.1177/1040638714547256 PMID: 25135011
- Bentley JM, Barankin B, Lauzon GJ. Paying more than lip service to lip lesions. Canadian Family Physician. 2003; 49:1111–6. PMID: 14526863
- Miller W, Griffin C, Campbell K. Muller and Kirk's Small Animal Dermatology. 7th ed. St Louis: Elsevier Saunders; 2012.

- Collet E, Jeudy G, Dalac S. Cheilitis, perioral dermatitis and contact allergy. European Journal of Dermatology. 2013; 23:303–7. https://doi.org/10.1684/ejd.2013.1932 PMID: 23568570
- Pilati SFM, Bianco BC, Vieira DSC, Modolo F. Histopathologic features in actinic cheilitis by the comparison of grading dysplasia systems. Oral Diseases. 2017; 23:219–24. https://doi.org/10.1111/odi.12597 PMID: 27759902
- Crimi S, Fiorillo L, Bianchi A, D'amico C, Amoroso G, Gorassini F, et al. Herpes virus, oral clinical signs and QoL: Systematic review of recent data. Viruses. 2019; 11:E463. https://doi.org/10.3390/v11050463 PMID: 31117264
- Baskin GB, Roberts ED, Kuebler D, Martin LN, Blauw B, Heeney J, et al. Squamous epithelial proliferative lesions associated with Rhesus Epstein-Barr virus in Simian Immunodeficiency Virus-Infected Rhesus monkeys. The Journal of Infectious Diseases. 1995; 172:535–9. https://doi.org/10.1093/infdis/172.2.535 PMID: 7622899
- Pettan-Brewer K, Drew M, Ramsay E, Mohr F, Lowenstine L. Herpesvirus particles associated with oral and respiratory lesions in a California desert tortoise (Gopherus agassizii). Journal of Wildlife Diseases. 1996; 32:521–6. https://doi.org/10.7589/0090-3558-32.3.521 PMID: 8827680
- Wellehan JF, Nichols DK, Li L, Kapur V, Acvp D. Three Novel Herpesviruses Associated with Stomatitis in Sudan Plated Lizards (Gerrhosaurus major) and a Black-Lined Plated Lizard (Gerrhosaurus nigrolineatus). Journal of Zoo and Wildlife Medicine. 2004; 35:50–4. https://doi.org/10.1638/03-011 PMID: 15193073
- Wellehan JFX, Johnson AJ, Latimer KS, Whiteside DP, Crawshaw GJ, Detrisac CJ, et al. Varanid herpesvirus 1: A novel herpesvirus associated with proliferative stomatitis in green tree monitors (Varanus prasinus). Veterinary Microbiology. 2005; 105:83–92. https://doi.org/10.1016/j.vetmic.2004.10.012
 PMID: 15627519
- Stacy BA, Wellehan JFX, Foley AM, Coberley SS, Herbst LH, Manire CA, et al. Two herpesviruses associated with disease in wild Atlantic loggerhead sea turtles (Caretta caretta). Veterinary Microbiology. 2008; 126:63

 –73. https://doi.org/10.1016/j.vetmic.2007.07.002 PMID: 17706378
- 24. Tseng M, Fleetwood M, Reed A, Gill VA, Harris RK, Moeller RB, et al. Mustelid Herpesvirus-2, a novel herpes infection in Northern sea otters (Enhydra lutris kenyoni). Journal of Wildlife Diseases. 2012; 48:181–5. https://doi.org/10.7589/0090-3558-48.1.181 PMID: 22247388
- Masters NJ, Stidworthy MF, Everest DJ, Dastjerdi A, Bäulmer S. Detection of EGHV-5 in a self-limiting papilloma-like lesion in the trunk of an Asian elephant (Elephas maximus). Veterinary Record. 2011; 169.
- Gagnon CA, Tremblay J, Larochelle D, Music N, Tremblay D. Identification of a novel herpesvirus associated with cutaneous ulcers in a fisher (Martes pennanti). Journal of Veterinary Diagnostic Investigation. 2011; 23:986–90. https://doi.org/10.1177/1040638711418615 PMID: 21908360
- Metgud R, Astekar M, Verma M, Sharma A. Role of viruses in oral squamous cell carcinoma. Oncology Reviews. 2012; 6:164–70. https://doi.org/10.4081/oncol.2012.e21 PMID: 25992219
- Ambinder RF. Gammaherpesviruses and "Hit-and-Run" oncogenesis. American Journal of Pathology. 2000; 156:1–3. https://doi.org/10.1016/S0002-9440(10)64697-4 PMID: 10623645
- Damania B. Oncogenic γ-herpesviruses: Comparison of viral proteins involved in tumorigenesis. Nature Reviews Microbiology. 2004; 2:656–68. https://doi.org/10.1038/nrmicro958 PMID: 15263900
- Moore PS, Chang Y. Why do viruses cause cancer? Highlights of the first century of human tumour virology. National Reviews Cancer. 2010; 10:878–89. https://doi.org/10.1038/nrc2961 PMID: 21102637
- Huang SH, Kozak PJ, Kim J, Habineza-Ndikuyeze G, Meade C, Gaurnier-Hausser A, et al. Evidence of an oncogenic gammaherpesvirus in domestic dogs. Virology. 2012; 427:107–17. https://doi.org/10. 1016/j.virol.2012.02.013 PMID: 22405628
- Dittmer DP, Damania B, Sin SH. Animal models of tumorigenic herpesviruses—An update. Current Opinion in Virology. 2015; 14:145–50. https://doi.org/10.1016/j.coviro.2015.09.006 PMID: 26476352
- Jha HC, Banerjee S, Robertson ES. The role of gammaherpesviruses in cancer pathogenesis. Pathogens. 2016; 5. https://doi.org/10.3390/pathogens5010018 PMID: 26861404
- Black W, Troyer RM, Coutu J, Wong K, Wolff P, Gilbert M, et al. Identification of gammaherpesvirus infection in free-ranging black bears (Ursus americanus). Virus Research. Elsevier B.V.; 2019; 259:46–53.
- International Union for Conservation of Nature, Species Survival Commission. Guidelines for Reintroductions and Other Conservation Translocations. Gland; 2013.
- Galbreath GJ, Hunt M, Clements T, Waits LP. An Apparent hybrid wild bear from Cambodia. Ursus. 2008: 19:85–6.
- van Devanter DR, Warrener P, Bennett L, Schultz ER, Coulter S, Garber RL, et al. Detection and analysis of diverse herpesviral species by consensus primer PCR. Journal of Clinical Microbiology. 1996; 34:1666–71. https://doi.org/10.1128/JCM.34.7.1666-1671.1996 PMID: 8784566

- Christensen RHB. ordinal-Regression Models for Ordinal Data [Internet]. 2019. https://CRAN.R-project.org/package=ordinal
- Steinmetz R, Garshelis DL, Chutipong W, Seuaturien N. Foraging ecology and coexistence of Asiatic black bears and sun bears in a seasonal tropical forest in Southeast Asia. Journal of Mammalogy. 2013; 94:1–18.
- O'Toole D, Fox JD. Chronic hyperplastic and neoplastic cutaneous lesions (Marjolin's ulcer) in hotbrand sites in adult beef cattle. Journal of Veterinary Diagnostic Investigation. 2003; 15:64–7. https://doi.org/10.1177/104063870301500115 PMID: 12580300
- 41. Gross TL, Ihrke PJ, Walder EJ, Affolter VK. Skin Diseases of the Dog and Cat: Clinical and Histopathological Diagnosis. Oxford: Blackwell Science; 2005.
- **42.** Huang CF, Chen L, Li YC, Wu L, Yu GT, Zhang WF, et al. NLRP3 inflammasome activation promotes inflammation-induced carcinogenesis in head and neck squamous cell carcinoma. Journal of Experimental and Clinical Cancer Research. 2017; 36. https://doi.org/10.1186/s13046-017-0589-y PMID: 28865486
- Bailey CC, Miller AD. Ulcerative cheilitis in a Rhesus macaque. Veterinary Pathology. 2012; 49:412–5. https://doi.org/10.1177/0300985811400443 PMID: 21383117
- 44. Mello FW, Melo G, Modolo F, Rivero ERC. Actinic cheilitis and lip squamous cell carcinoma: Literature review and new data from Brazil. Journal of Clinical and Experimental Dentistry. 2019; 11:e62–9. https://doi.org/10.4317/jced.55133 PMID: 30697396
- **45.** Schena D, Fantuzzi F, Girolomoni G. Contact allergy in chronic eczematous lip dermatitis. European Journal of Dermatology. 2008; 18:688–92. https://doi.org/10.1684/ejd.2008.0520 PMID: 18955202
- **46.** Rosińska-Więckowicz A, Misterska M, Bartoszak L, Żaba R, Silny W. Cheilitis-case study and literature review. Advances in Dermatology and Allergology. 2011; 28:231–9.
- **47.** Longnecker R, Neipel F. Introduction to the human gamma-herpesviruses. In: Avin A, Campadelli-Fiume G, Mocarski E, Moore PS, Roizman B, Whitley R, et al., editors. Human Herpesviruses: Biology, Therapy, and Immunoprophylaxis. 1st ed. Cambridge: Cambridge University Press; 2007. p. 341–59.
- **48.** Everly D, Sharma-Walia N, Sadagopan S, Chandran B. Herpesviruses and cancer. In: Robertson ES, editor. Cancer Associated Viruses. 1st ed. New York: Springer; 2012. p. 133–67.
- Gulley ML, Tang W. Laboratory assays for Epstein-Barr virus-related disease. Journal of Molecular Diagnostics. 2008; 10:279–92. https://doi.org/10.2353/jmoldx.2008.080023 PMID: 18556771
- Estep RD, Wong SW. Rhesus macaque rhadinovirus-associated disease. Current Opinion in Virology. Elsevier B.V.; 2013. p. 245–50. https://doi.org/10.1016/j.coviro.2013.05.016 PMID: 23747119
- White DW, Beard RS, Barton ES. Immune modulation during latent herpesvirus infection. Immunological Reviews. 2012; 245:189–208. https://doi.org/10.1111/j.1600-065X.2011.01074.x PMID: 22168421
- **52.** Pellett PE, Roziman B. Herpesviridae. In: Knipe DM, Howley PM, editors. Fields Virology. 6th ed. Philadelphia: Lippincott Williams and Watkins; 2013. p. 1802–21.
- Smith JA, Wellehan JFX, Pogranichniy RM, Childress AL, Landolfi JA, Terio KA. Identification and isolation of a novel herpesvirus in a captive mob of eastern grey kangaroos (Macropus giganteus). Veterinary Microbiology. 2008; 129:236

 –45. https://doi.org/10.1016/j.vetmic.2007.11.019 PMID: 18191922
- 54. van Elk CE, van de Bildt MWG, de Jong AAW, Osterhaus ADME, Kuiken T. Genital herpesvirus in bottlenose dolphins (Tursiops truncatus): Cultivation, epidemiology, and associated pathology. Journal of Wildlife Diseases. 2009; 45:895–906. https://doi.org/10.7589/0090-3558-45.4.895 PMID: 19901366
- 55. King DP, Hure MC, Goldstein T. Aldridge BM, Gulland FMD, Saliki JT et al. Otarine herpesvirus-1: a novel gammaherpesvirus associated with urogenital carcinoma in California sea lions (*Zalophus californianus*). Veterinary Microbiology. 2002; 86:131–137. https://doi.org/10.1016/s0378-1135(01)00497-7 PMID: 11888696
- Smoller BR. Squamous cell carcinoma: From precursor lesions to high-risk variants. Modern Pathology. 2006; 19:88–92. https://doi.org/10.1038/modpathol.3800509 PMID: 16446718
- Jadotte YT, Schwartz RA. Solar cheilosis: An ominous precursor: Part I. Diagnostic insights. Journal of the American Academy of Dermatology. 2012; 66:173–84. https://doi.org/10.1016/j.jaad.2011.09.040 PMID: 22243721
- Strieder L, Coutinho-Camillo CM, Costa V, da Cruz Perez DE, Kowalski LP, Kaminagakura E. Comparative analysis of three histologic grading methods for squamous cell carcinoma of the lip. Oral Diseases. 2017; 23:120–5. https://doi.org/10.1111/odi.12586 PMID: 27667675
- 59. Wood NH, Khammissa R, Meyerov R, Lemmer J, Feller L. Actinic cheilitis: A case report and a review of the literature. European Journal of Dentistry. 2011; 5:101–6. PMID: 21228959
- Ichihashi M, Nagai H, Matsunaga K. Sunlight is an important causative factor of recurrent herpes simplex. Cutis. 2004; 74:14–8. PMID: 15603217

- Lucas RM, Mcmichael AJ, Armstrong BK, Smith WT. Estimating the global disease burden due to ultraviolet radiation exposure. International Journal of Epidemiology. 2008; 37:654–67. https://doi.org/10. 1093/ije/dyn017 PMID: 18276627
- **62.** Sellheyer K. Pathogenesis of solar elastosis: synthesis or degradation? Journal of Cutaneous Pathology. 2003; 30:123–7. https://doi.org/10.1034/j.1600-0560.2003.00018.x PMID: 12641791
- O'Gorman SM, Torgerson RR. Contact allergy in cheilitis. International Journal of Dermatology. 2016; 55:e386–91. https://doi.org/10.1111/ijd.13044 PMID: 26547761
- 64. Campbell DE, Boyle RJ, Thornton CA, Prescott SL. Mechanisms of allergic disease—environmental and genetic determinants for the development of allergy. Clinical and Experimental Allergy. 2015; 45:844–58. https://doi.org/10.1111/cea.12531 PMID: 25772780
- 65. Souza LR, Fonseca-Silva T, Santos CCO, Oliveira MVM, Corrêa-Oliveira R, Guimarães ALS, et al. Association of mast cell, eosinophil leucocyte and microvessel densities in actinic cheilitis and lip squamous cell carcinoma. Histopathology. 2010; 57:796–805. https://doi.org/10.1111/j.1365-2559.2010. 03721.x PMID: 21166694
- 66. Gaje PN, Amalia Ceausu R, Jitariu A, Stratul SI, Rusu LC, Popovici RA, et al. Mast cells: Key players in the shadow in oral inflammation and in squamous cell carcinoma of the oral cavity. BioMed Research International. 2016;235080. https://doi.org/10.1155/2016/9235080 PMID: 27847826
- 67. Terio KA, Marker L, Munson L. Evidence for chronic stress in captive but not free-ranging cheetahs (Acinonyx jubatus) based on adrenal morphology and function. Journal of Wildlife Diseases. 2004; 40:259–66. https://doi.org/10.7589/0090-3558-40.2.259 PMID: 15362825
- **68.** Rojas IG, Spencer ML, Zapata PA, Martinez A, Alarcon R, Marchesani FJ, et al. CD8+ and FoxP3+ T-cell infiltration in actinic cheilitis. International Journal of Dermatology. 2017; 56:54–62. https://doi.org/10.1111/jjd.13446 PMID: 27778327