


RESEARCH ARTICLE

Structural changes to the uterus of the dwarf ornate wobbegong shark (*Orectolobus ornatus*) during pregnancy

Alice L. Buddle¹ | Nicholas M. Otway² | James U. Van Dyke³ |
Michael B. Thompson¹ | Christopher R. Murphy⁴ | Samson N. Dowland⁴ |
Colin A. Simpfendorfer⁵ | Megan T. Ellis^{2,6} | Camilla M. Whittington¹ 

¹School of Life and Environmental Sciences, The University of Sydney, Sydney, New South Wales, Australia

²New South Wales Department of Primary Industries, Port Stephens Fisheries Institute, Taylors Beach, New South Wales, Australia

³School of Molecular Sciences, College of Science, Health and Engineering, La Trobe University, Melbourne, Victoria, Australia

⁴School of Medical Sciences (Anatomy and Histology) and The Bosch Institute, The University of Sydney, Sydney, New South Wales, Australia

⁵College of Science of Engineering and Centre for Sustainable Tropical Fisheries and Aquaculture, James Cook University, Townsville, Queensland, Australia

⁶Gladstone Ports Corporation, Gladstone, Queensland, Australia

Correspondence

Camilla M. Whittington, School of Life and Environmental Sciences, The University of Sydney, Heydon-Laurence Building (A08), Sydney, NSW 2006, Australia.
Email: camilla.whittington@sydney.edu.au

Funding information

Australian Research Council, Grant/Award Number: DP1801103370

Abstract

Embryos of the viviparous dwarf ornate wobbegong shark (*Orectolobus ornatus*) develop without a placenta, unattached to the uterine wall of their mother. Here, we present the first light microscopy study of the uterus of *O. ornatus* throughout pregnancy. At the beginning of pregnancy, the uterine luminal epithelium and underlying connective tissue become folded to form uterine ridges. By mid to late pregnancy, the luminal surface is extensively folded and long luminal uterine villi are abundant. Compared to the nonpregnant uterus, uterine vasculature is increased during pregnancy. Additionally, as pregnancy progresses the uterine epithelium is attenuated so that there is minimal uterine tissue separating large maternal blood vessels from the fluid that surrounds developing embryos. We conclude that the uterus of *O. ornatus* undergoes an extensive morphological transformation during pregnancy. These uterine modifications likely support developing embryos via embryonic respiratory gas exchange, waste removal, water balance, and mineral transfer.

KEYWORDS

chondrichthyes, lecithotrophy, morphology, reproduction, viviparity

1 | INTRODUCTION

Viviparity is the most common form of reproduction in sharks (Wourms, 1981). In contrast to oviparous sharks that oviposit fertilized eggs in the external environment, viviparous sharks retain developing eggs in their uterus until birth (Hamlett, Kormanik, Storrie, Stevens, & Walker, 2005). Viviparity has evolved independently from oviparous ancestry at least eight times in chondrichthyans (sharks and rays; Blackburn, 2015; Buddle, Van Dyke, Thompson, Simpfendorfer, & Whittington, 2018; Naylor et al., 2012). Multiple origins of viviparity among sharks have resulted in a variety of reproductive strategies to

provide embryos with respiratory gas exchange, waste removal, water, and nutrients (Buddle et al., 2018; Hamlett et al., 2005). Nutrients can be supplied to embryos primarily from the yolk of the egg (lecithotrophy), or these yolk stores can be supplemented by non-yolk derived maternal nutrients during pregnancy (matrotrophy; Wourms, Grove, & Lombardi, 1988; Hamlett et al., 2005). Matrotrophic forms of viviparity are diverse in sharks and likely evolved from lecithotrophic ancestry (Blackburn, 2015; Wourms et al., 1988). Hence, identifying the uterine structures involved in supporting pregnancy in lecithotrophic species can provide information about the early evolution of viviparity (Blackburn, Gavelis,

Anderson, Johnson, & Dunlap, 2010; Kormanik, 1993; Wourms, 1977; Wourms & Lombardi, 1992).

Lecithotrophic viviparity is more common than matrotrophic viviparity in sharks: seven of the nine extant shark orders contain lecithotrophic viviparous species, whereas matrotrophic viviparous species are confined to three shark orders (Buddle et al., 2018). Despite the prevalence of lecithotrophic viviparity in sharks, descriptions of uterine structural changes associated with pregnancy are limited to several species of dogfish (order squaliformes; Braccini, Hamlett, Gillanders, & Walker, 2007; Hamlett et al., 2005; Hamlett & Hysell, 1998; Jollie & Jollie, 1967; Moura, Nunes, Bandarra, Serrano Gordo, & Figueiredo, 2011; Paiva et al., 2012; Ranzi, 1934) and the common sawshark (*Pristiophorus cirratus*, order Pristiophoriformes; Stevens, 2002; Hamlett et al., 2005). The dwarf orate wobbegong (*Orectolobus ornatus*) is a species of carpet shark (Orectolobiformes; Compagno, Dando, & Fowler, 2005). Within the order Orectolobiformes, there are both, oviparous and viviparous species (Buddle et al., 2018). Therefore, species of Orectolobiformes provide an important model system for testing hypotheses about the transition from oviparity to viviparity in sharks (Blackburn, 2015; Buddle et al., 2018).

O. ornatus has been classified as a viviparous lecithotrophic species because the total organic mass of full-term embryos is 32–33% lower than the total organic mass of uterine eggs (Huveneers, Otway, Harcourt, & Ellis, 2011). The decrease in total organic mass between uterine eggs and full-term embryos is attributed to the metabolic costs associated with embryonic growth (Huveneers et al., 2011; Van Dyke & Beaupre, 2011; Wourms, 1981). At the same time, there is a 44–89% increase in wet mass between uterine eggs and full-term embryos, which is attributed to embryonic uptake of water and inorganic matter (ash; Huveneers et al., 2011). Water and inorganic matter, as well as gas exchange, are provided to developing embryos by the fluid that surrounds embryos during pregnancy (Ellis & Otway, 2011; Otway & Ellis, 2012). This fluid is secreted by the uterine wall in early pregnant *O. ornatus* (Ellis & Otway, 2011). During the early stages of embryonic development, *O. ornatus* are encapsulated by an egg case (Ellis & Otway, 2011). As pregnancy progresses, the egg capsule disintegrates, and embryos develop freely in uterine fluid that is derived from seawater (Ellis & Otway, 2011). This uterine environment is created by females periodically exchanging the uterine fluid with the external seawater (Ellis & Otway, 2011; Kormanik, 1993; Tomita, Cotton, & Toda, 2016).

The process of introducing external seawater into the uterus during pregnancy occurs in other lecithotrophic sharks and is termed uterine flushing (Ellis & Otway, 2011; Kormanik, 1993; Tomita et al., 2016). Uterine flushing likely removes embryonic wastes and may allow embryos to access oxygen and inorganic ions from the seawater (Ellis & Otway, 2011; Tomita et al., 2016). Additionally, *O. ornatus* embryos can complete embryonic development in an artificial uterus containing filtered, autoclaved seawater (Otway & Ellis, 2012). Our aim was to use light microscopy to identify uterine structures that could support embryonic development in *O. ornatus*. This is the first morphological study on the uterine structures that are involved in supporting embryonic development through pregnancy in any Orectolobiform. Given that dry mass data suggest that *O. ornatus*

embryos are lecithotrophic, we tested the hypothesis that the uterus of *O. ornatus* lacks the structural specializations for the allocation of nutrients to developing embryos.

2 | METHODS

2.1 | Sample collection

Eighteen sexually mature female *O. ornatus* (De Vis, 1883) were used in this study (five nonpregnant and thirteen pregnant). All tissue samples in this study were from sharks used by Ellis and Otway (2011), collected opportunistically from commercial fishing operations off Coffs Harbour and Nambucca Heads, Australia. The sharks were collected under an Animal Research Authority (ACEC 03/04—Port Stephens) from the NSW Department of Primary Industries (Fisheries NSW) Animal Care and Ethics Committee issued in accordance with the National Health and Medical Research Council Australian code of practice for the care and use of animals for scientific purposes. The research project and its associated sampling protocols were conducted under a scientific research permit (Permit No. P01/0059[A]) issued by the NSW Department of Primary Industries (Fisheries NSW).

The ovaries of nonpregnant females had previtellogenic white follicles (diameter equal to or greater than 5 mm) or preovulatory vitellogenic follicles (diameter equal to or greater than 30 mm) but no eggs were present in the uterus (Huveneers, Walker, Otway, & Harcourt, 2007). Females were classified as pregnant if eggs, or macroscopically visible embryos, were present in their uterus (Ellis & Otway, 2011; Huveneers et al., 2007). We split the 13 pregnant females into three groups based on the month the female was collected, and the developmental stage of her embryos (Figure 1). The month the female was collected is an accurate predictor of pregnancy because *O. ornatus* has a synchronous reproductive cycle with a 10–11-month gestation period; uterine eggs (mean diameter of 48.50 mm) are present in pregnant females in November to December and parturition occurs in September to October (Figure 1; Ellis & Otway, 2011; Huveneers et al., 2007). Early pregnant females ($n = 6$) were collected between November and early February and were defined by the presence of uterine eggs or embryos with external yolk sacs (1–4 months into pregnancy; Figure 1). Mid pregnant females ($n = 5$) were collected in late February to the end of April and contained embryos with both an external yolk sac and an internal yolk sac (5–6 months into pregnancy; Figure 1). Late pregnant females ($n = 2$) were collected in August to September and contained embryos that had an internal yolk sac but no external yolk sac (8–10 months into pregnancy; Figure 1).

2.2 | Light microscopy

Small (1 cm^3) tissue samples were dissected from the paired uteri of each female and immediately fixed in 10% neutral buffered formalin for 24 hr. Samples were then rinsed and stored in 70% ethanol prior to paraffin embedding. Uterine tissues were then dehydrated through

FIGURE 1 *Orectolobus ornatus* timeline of embryonic development. Three stages of pregnancy were examined in this study: early (November–January), mid (February–May), late (August–September). Uterine flushing begins at the end of early pregnancy, 3–4 months into the gestation period. Grey indicates yolk sac, black indicates embryonic mass

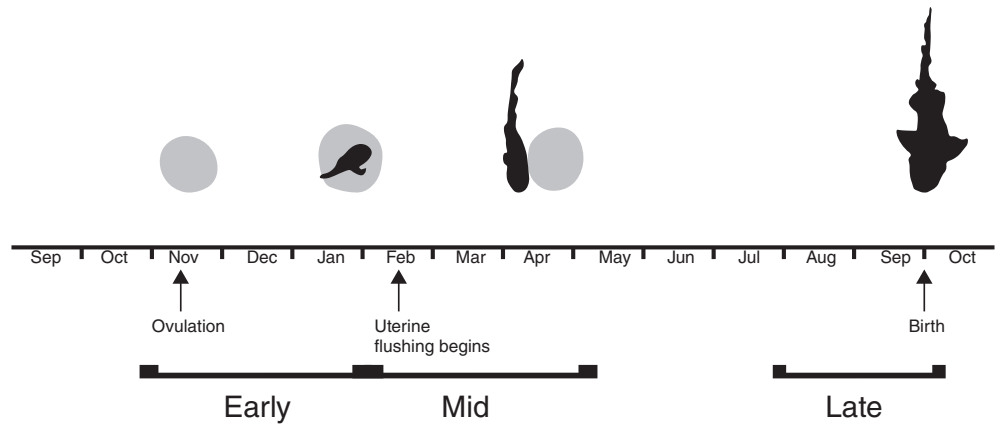

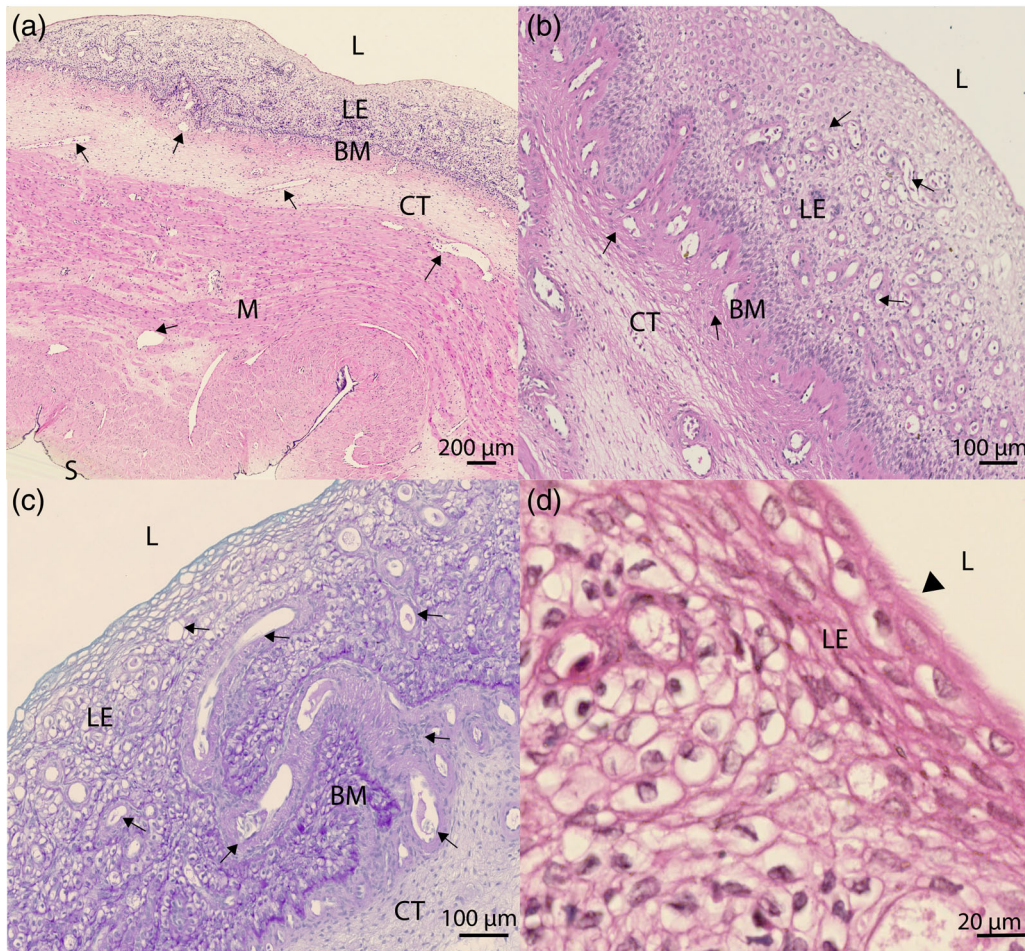

FIGURE 2 *Orectolobus ornatus*, light micrographs of histological sections of the uterus of nonpregnant females. Uterine lumen (L). (a) The uterine wall consists of a highly stratified luminal epithelium (LE), a connective tissue layer (CT), smooth muscle layers (M), and an outer serosa (S). Blood vessels (arrows) occur in the connective tissue and muscle layers. (b,c) A network of coiled blood vessels (arrows) in the connective tissue layer penetrate the basement membrane (BM) and the luminal epithelial cell layers (LE). (c) Acidic mucosubstances (blue) occur on the apical surface of the luminal epithelial cells. Neutral mucosubstances (purple) are concentrated in the basement membrane of the luminal epithelium. (d) Cilia appear on some squamous luminal epithelial cells (arrowhead). (a,b,d) Sections stained with hematoxylin and eosin; "c" section stained with Periodic acid-Schiff and Alcian blue

a series of alcohol concentrations (70–100%) and infiltrated with paraffin. Paraffin blocks were sectioned at ~4 µm thick on a Tissue-Tek Accu-Cut™ microtome (Sakura, Tokyo, Japan). Sections were mounted

onto glass slides and dried at 37°C for a minimum of 12 hr. Slides were stained with either Harris' hematoxylin and Putt's eosin or the combined Alcian blue (AB)/Periodic acid-Schiff (PAS) procedure

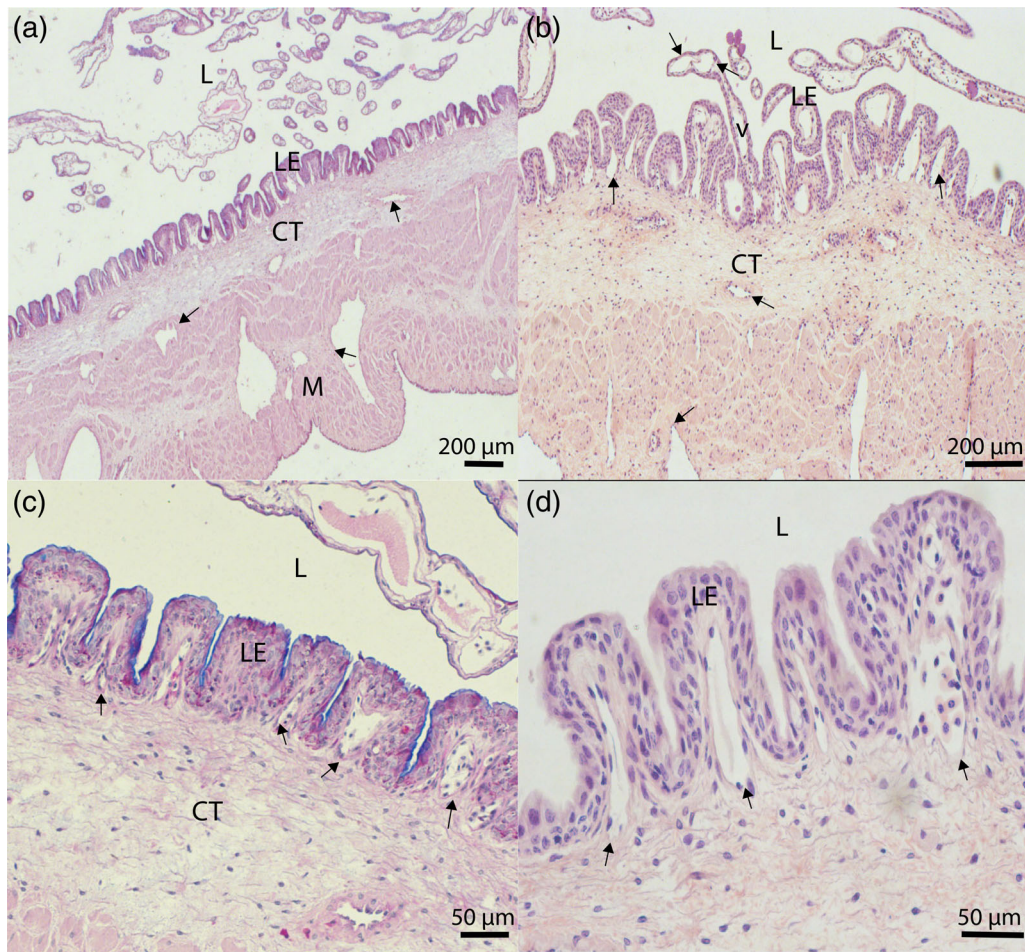

FIGURE 3 *Orectolobus ornatus*, light micrographs of histological sections of the uterus of early pregnant females. Uterine lumen (L). (a) Longitudinal folds in the luminal epithelium (LE) and underlying lamina propria result in the formation of uterine ridges. Large blood vessels (arrows) occur in the smooth muscle layer (M), connective tissue (CT) layer. (b) Thin uterine villi (v) contain numerous small capillaries (arrows). (c) Neutral mucosubstances (purple) are present in the luminal epithelium (LE). Acidic mucosubstances (blue) occur on the apical surface of luminal epithelial cells (LE). (d) Uterine ridges consist of a stratified cuboidal epithelial cell with a connective tissue core. a, b, d sections stained with hematoxylin and eosin; "c" section stained with periodic acid-Schiff and Alcian blue

(pH of Alcian blue = 2.5; Kiernan, 2015). Sections were mounted with BDH DPX mounting medium (Fronine Laboratory Supplies, NSW, Australia) and covered with glass coverslips. Slides were viewed with a Zeiss deconvolution microscope (Carl Zeiss Pty. Ltd., North Ryde, NSW, Australia) in brightfield mode and imaged using a Zeiss AxioCam HR digital color CCD camera and Axio Scan Slide Scanner (Carl Zeiss Pty. Ltd.).

3 | RESULTS

3.1 | Uterus of nonpregnant *O. ornatus*

The luminal uterine epithelium of nonpregnant *O. ornatus* consists of stratified squamous epithelial cells (Figure 2a-c). The basement membrane separates the stratified luminal epithelium from the connective tissue layer (Figure 2b,c). The outer muscular wall is composed of smooth muscle and is enclosed by a serosal layer with a simple squamous mesothelium (Figure 2a). A network of coiled blood vessels in the

uterine wall penetrate the basement membrane and the luminal epithelium (Figure 2b,c). Blue staining on the surface of the luminal epithelial cells indicates the presence of acidic mucosubstances (Alcian Blue+ material; Figure 2c). The underlying luminal epithelial cell layers and the basement membrane stain purple, indicating the presence of neutral mucosubstances (PAS+ material; Figure 2c). In some areas of the uterine wall, surface squamous luminal epithelial cells are ciliated (Figure 2d).

3.2 | Early pregnant

The luminal epithelium and lamina propria are longitudinally folded in early pregnant *O. ornatus*, forming uniform uterine ridges that protrude into the lumen (Figure 3). Some of the folds project further into the lumen resulting in the formation of uterine villi that are thinner than the uterine ridges (Figure 3b). Uterine ridges consist of cuboidal epithelial cells and a connective tissue core that contains capillaries (Figure 3b-d). The epithelium differs along the uterine villi; bases of the

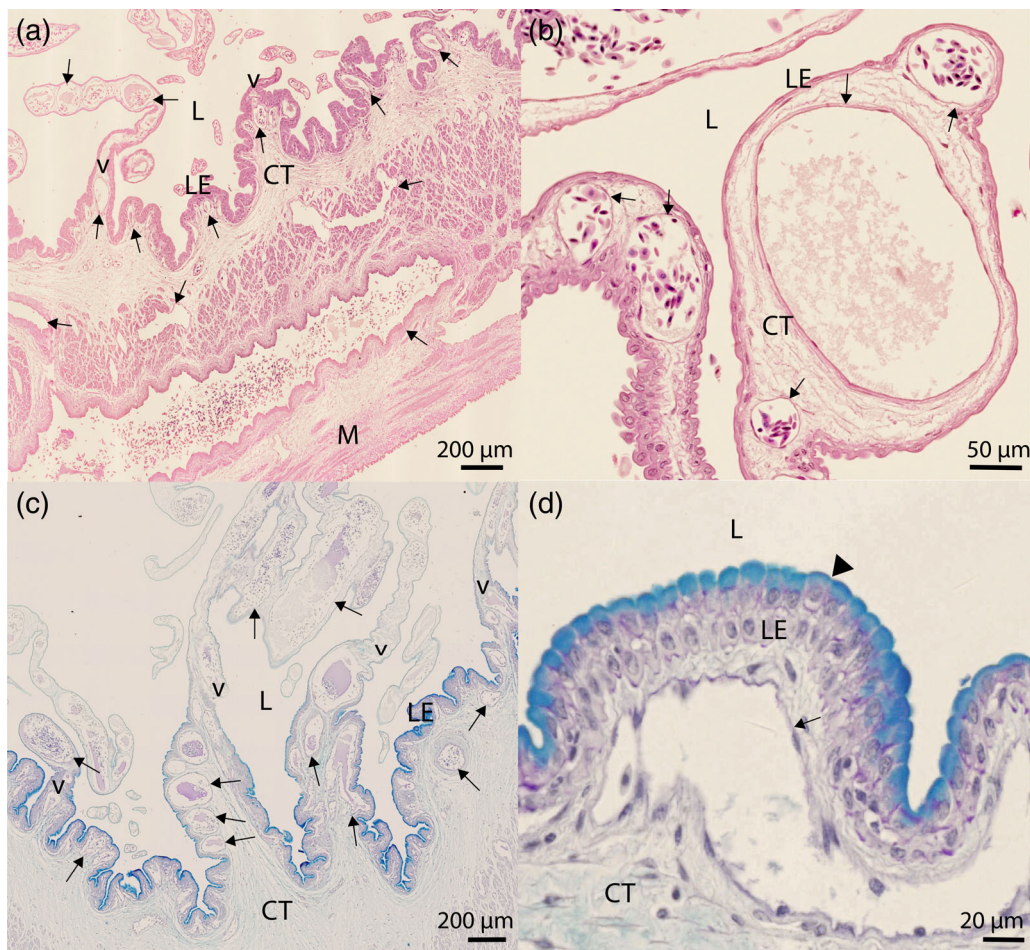

FIGURE 4 *Oreotolobus ornatus*, light micrographs of histological sections of the uterus of mid pregnant females. Uterine lumen (L). (a) The luminal epithelium (LE) is irregularly folded and blood vessels in the connective tissue layer are close to the surface of the LE. Long uterine villi (v) with numerous blood vessels (arrows) project into the lumen (L). Large blood vessels are present in the smooth muscle layer (M). (b) Uterine villi consist of a thin simple squamous luminal epithelium (LE), a connective tissue core and blood vessels (arrows). (c) Acidic mucosubstances (blue) are more prominent on the luminal surface of the epithelial cells that enclose the base of the uterine villi (v) than the luminal tips. (d) Neutral mucosubstances (purple) are present in the luminal epithelial cell layer. Acidic mucosubstances (blue) are present on the apical surface of the luminal epithelial cells (arrowhead). a and b sections stained with hematoxylin and eosin; c and d sections stained with periodic acid-Schiff and Alcian blue

villi are covered by a stratified cuboidal epithelium, which transitions to a simple squamous epithelium enclosing the tips of the villi (Figure 3b). There is minimal loose connective tissue between the endothelium of maternal capillaries and the luminal epithelium of the uterine villi (Figure 3b,d). Acidic mucosubstances (AB+ material) are present on the surface of the cuboidal epithelial cells (Figure 3c). Neutral mucosubstances (PAS+ material) are present in the cuboidal epithelial cell layers (Figure 3c).

3.3 | Mid pregnant

The uterine villi in mid pregnant *O. ornatus* are longer and more numerous than the uterine villi in early pregnant females (Figure 4a-b). Each of the uterine villi contains numerous large blood vessels and smaller capillaries that are closely associated with the enclosing simple squamous luminal epithelium (Figure 4). The uterine ridges contain a

large loose connective tissue core with capillaries (Figure 4a-c). The blood vessels in the uterine muscle layers of mid pregnant *O. ornatus* (Figure 4a) are much larger than the blood vessels in the muscular layers of early pregnant *O. ornatus* (Figure 3a). Neutral mucosubstances (PAS+ material) occur between the cuboidal luminal epithelial cells and in the blood vessels (Figure 4c,d). Acidic mucosubstances (AB+ material) dominate at the apical surface of the luminal epithelial cells (Figure 4c,d). Alcian blue staining is more prominent on the surface of the cuboidal epithelial cells than the squamous epithelial cells that enclose the tips of the uterine villi (Figure 4c).

3.4 | Late pregnant

The structure of the uterine ridges and uterine villi of late pregnant *O. ornatus* females (Figure 5) is similar to the uterine ridges and

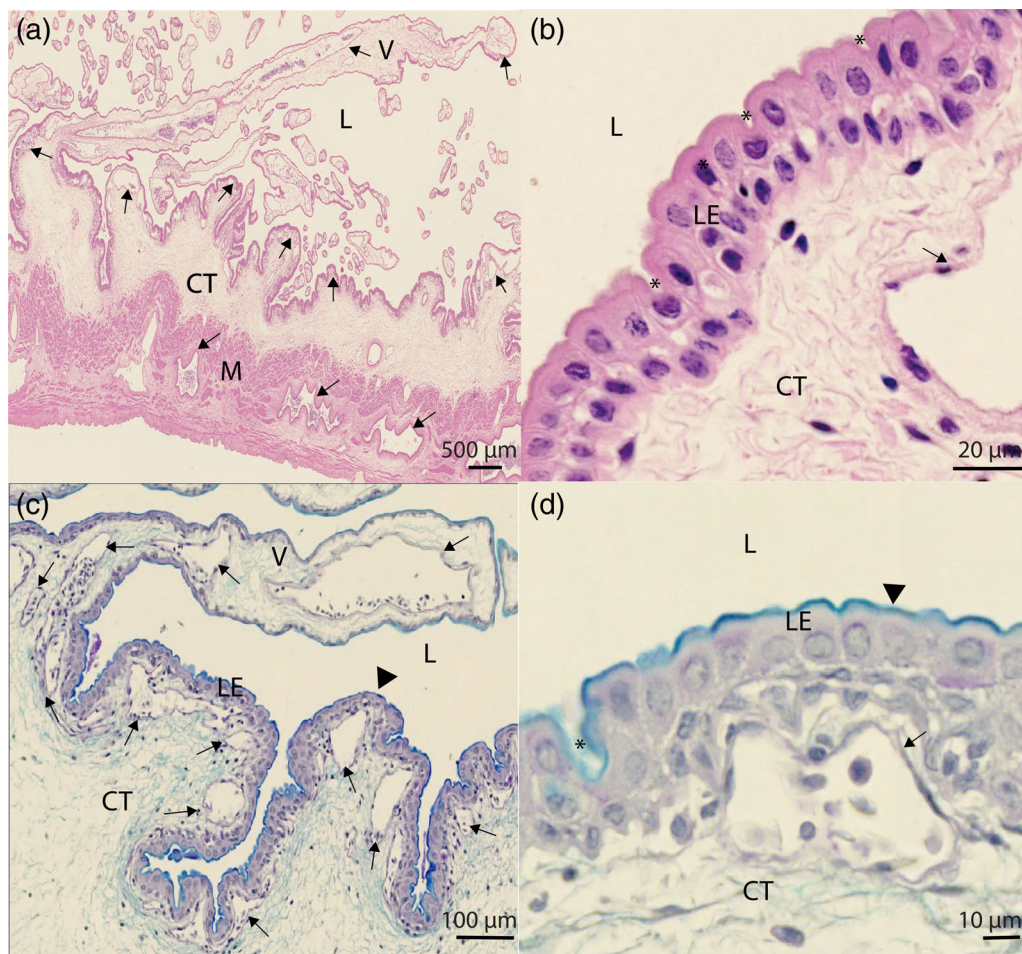

FIGURE 5 *Orectolobus ornatus*, light micrographs of histological sections of the uterus of late pregnant females. Uterine lumen (L). (a) Long uterine villi (v) containing large blood vessels (arrows) project into the lumen. Folding of the luminal epithelium (LE) creates branched uterine ridges that contain many blood vessels (arrows). Blood vessels (arrows) are present in the connective tissue (CT) layer and smooth muscle layer (M). (b) The cuboidal epithelial cells are indented creating a wavy appearance along the luminal surface (*). The underlying connective tissue layer contains numerous blood vessels (arrows). (c) Acidic mucosubstances (blue) are prominent on the apical luminal surface of the cuboidal epithelial cells (LE). The squamous epithelial cells enclosing the luminal tips of the uterine villi (V) are lightly stained with blue. (d) Cuboidal epithelial cells on the luminal surface of the uterine ridges stain positively for acidic mucosubstances (blue, arrowhead). Minimal purple staining in the cytoplasm of the cuboidal epithelial cells indicates the presence of neutral mucosubstances. a and b sections stained with hematoxylin and eosin; c and d sections stained with periodic acid-Schiff and Alcian blue

uterine villi in mid pregnant *O. ornatus* females. Large blood vessels and capillaries are abundant in each of the villi (Figure 5a,c). The luminal epithelium covering the capillaries in the uterine ridges consists of cuboidal epithelial cells (Figure 5b,d). Blue staining at the apical surface of the cuboidal epithelium indicates the presence of acidic mucosubstances (AB+ material), and neutral mucosubstances are shown by the faint purple staining in the cuboidal cells (PAS+ material Figure 5c,d). The Alcian blue staining is stronger on the luminal surface of the cuboidal epithelial cells than the squamous epithelial cells of the uterine villi (Figure 5c).

4 | DISCUSSION

Morphological changes in the uterus of *O. ornatus* during pregnancy suggest that the uterine wall facilitates embryonic development.

Major modifications to the structure of the uterine wall during pregnancy include an increase in uterine surface area via the development of uterine ridges and uterine villi, an increase in uterine vascularity, and a reduction in the uterine tissue that separates the maternal blood vessels from the uterine fluid. Similar uterine changes also occur in other lecithotrophic sharks including spiny dogfish, *Squalus acanthias* (Hamlett & Hysell, 1998; Jollie & Jollie, 1967); birdbeak dogfish, *Deania calcea* (Paiva et al., 2012); Portugese dogfish, *Centroscymnus coelolepis* (Moura et al., 2011); piked spurdog, *S. megalops* (Braccini et al., 2007), and the lecithotrophic common sawshark, *Pristiophorus cirratus* (Hamlett et al., 2005; Stevens, 2002). Common changes to the uterus during pregnancy in diverse lecithotrophic shark clades suggests that structural uterine modifications are homoplasies that support shared embryonic demands across these taxa. These likely include mechanisms for embryonic respiration, and potentially waste

removal, and transfer of water and minerals. Comparisons with the uterus of gravid oviparous sharks are, however, required to confirm that these uterine changes are not a pleisomorphy that lecithotrophic viviparous sharks have retained from their oviparous ancestors. Currently, the only published data on the structure of the uterus of any oviparous shark are a light micrograph and an electron-micrograph of the stratified uterine epithelium of the blotchy swell shark, *Cephaloscyllium umbratile* (Hamlett et al., 2005; Otake, 1990). Long vascularized uterine villi are absent in *C. umbratile*, and other oviparous chondrichthyans, such as the little skate, *Raja erinacea*, and the clearnose skate, *Raja eglanteria* (Hamlett et al., 2005; Hamlett & Hysell, 1998). The lack of extensive uterine villus formation in the oviparous chondrichthyans investigated so far supports the hypothesis that vascularized uterine villi are a synapomorphy for viviparity.

4.1 | The formation of uterine ridges and uterine villi—Site for respiratory gas exchange?

The development of uterine ridges and uterine villi is the most striking difference between the uterus of nonpregnant and pregnant *O. ornatus*. Folding of the uterine luminal surface increases the surface area available for potential exchange between mothers and embryos in lecithotrophic viviparous sharks (Hamlett et al., 2005; Hamlett & Hysell, 1998; Jollie & Jollie, 1967). As pregnancy progresses in *O. ornatus*, sections of the epithelium covering the uterine ridges project into the lumen, and long uterine villi form. These long uterine villi cover the luminal surface of mid and late pregnant *O. ornatus*. Uterine villi that appear to increase in length and density as embryos grow and develop are associated with pregnancy in other lecithotrophic sharks (Cotton, Grubbs, Dyb, Fossen, & Musick, 2015; Girard & Du Buit, 1999; Hamlett & Hysell, 1998; Moura et al., 2011; Needham, 1942; Paiva et al., 2012; Yano, 1995). As in other lecithotrophic sharks, the uterine villi of pregnant *O. ornatus* include capillaries and large blood vessels that distort the luminal uterine epithelium to a thin layer of cells (Hamlett et al., 2005; Jollie & Jollie, 1967). Efficient gas exchange requires an increased surface area, enhanced vascularisation, and a reduction in diffusion distances (Tomita et al., 2016). The formation of vascularized uterine villi during pregnancy achieve all of these requirements and hence likely functions to facilitate respiratory gas exchange (Hamlett et al., 2005; Hamlett & Hysell, 1998; Jollie & Jollie, 1967). At mid-pregnancy, *O. ornatus* females begin to flush the uterus with the external seawater, which may also contribute to embryonic gas exchange (Figure 1; Ellis & Otway, 2011; Tomita et al., 2016). Since embryonic oxygen demand increases with increasing size of the embryo during pregnancy (Tomita et al., 2016; Tullis & Peterson, 2000), long uterine villi and uterine flushing may both be necessary to meet the respiratory demands of the developing embryos. Additionally, urea concentrations in the uterine fluid significantly decrease when uterine flushing begins in *O. ornatus*, which suggests that exchanging the uterine fluid with the external seawater removes embryonic wastes (Ellis & Otway, 2011). Uterine flushing occurs intermittently during pregnancy in *O. ornatus* (Ellis & Otway, 2011). Hence, the long

uterine villi of mid and late pregnant *O. ornatus* may be required to support embryonic respiration and waste removal in the intervals between the introduction of external seawater. Future work should investigate the contribution of the uterine villi to embryonic gas exchange during pregnancy in *O. ornatus* by determining the frequency of uterine flushing, and the oxygen diffusing capacity of the uterine wall (Tomita et al., 2016, 2017).

4.2 | The cuboidal and squamous uterine luminal epithelium

The luminal epithelium of *O. ornatus* has distinct epithelial cell types at different stages of the reproductive cycle. Ciliated epithelial cells are present in some uterine regions of nonpregnant females, but not in any uterine region of pregnant *O. ornatus*. Cilia may contribute to sperm transportation after copulation, or facilitate sperm storage in the female reproductive tract (Hamlett, Musick, Hysell, & Sever, 2002; Storrie, Walker, Laurenson, & Hamlett, 2008). In pregnant females, the luminal epithelium consists of either stratified cuboidal cells or a single layer of squamous cells. The squamous epithelial cells overlay capillaries in the luminal tips of the uterine villi, which suggests exchange of respiratory gases via passive diffusion (Jollie & Jollie, 1967; Storrie, Walker, Laurenson, & Hamlett, 2009). The function of the cuboidal cells that cover the uterine ridges is less clear. Inter-cellular spaces in the cuboidal epithelial layers may be involved in water and mineral transfer (Storrie et al., 2009). In lecithotrophic *S. acanthias*, the uterine epithelium contains carbonic anhydrase, which is an enzyme involved in the interconversion of carbon dioxide and bicarbonate ions (Flügel & Lutjen-Drecoll, 1991; Hamlett et al., 2005). The activity of carbonic anhydrase in the uterine epithelium acidifies the uterine fluid to a pH of ~6 and removes carbon dioxide from the uterine fluid (Hamlett et al., 2005; Kormanik, 1988). Acidification of the uterine environment may function to remove embryonic wastes by converting ammonia (NH_3) to the less toxic ammonium (NH_4^+ ; Hamlett et al., 2005; Kormanik, 1988). Indentations of the luminal surface of the cuboidal uterine epithelium (Figure 5) suggest an absorptive function, potentially of embryonic wastes during pregnancy. To test the hypothesis that the cuboidal epithelium of pregnant *O. ornatus* is involved in embryonic waste removal, future work should determine if carbonic anhydrases (enzymes that facilitate carbon dioxide exchange) are present in these cuboidal epithelial cells. In *S. acanthias*, the uterine epithelial cells may also have an osmoregulatory function, but direct evidence for this function is lacking (Hamlett et al., 2005; Jollie & Jollie, 1967). Like *O. ornatus*, *S. acanthias* flushes the uterus with the external seawater throughout the majority of pregnancy (Ellis & Otway, 2011; Kormanik, 1993). Therefore, an osmoregulatory function is likely for the uterus of both *O. ornatus* and *S. acanthias*, as the uterine wall is responsible for separating uterine fluid that resembles seawater for the majority of pregnancy, from the maternal blood system (Ellis & Otway, 2011). Future work should use molecular techniques to determine if ion transporters involved in osmoregulation are present in the uterus of

pregnant *O. ornatus*. The presence of these transporters would provide evidence for the hypothesis that the uterus of *O. ornatus* has an osmoregulatory function during pregnancy.

4.3 | Histological features that suggest uterine secretions

The uterine epithelia of primarily lecithotrophic sharks including *P. cirratus*, *D. calcea*, the gulper shark, *Centrophorus granulosus*, and the great lanternshark, *Etmopterus princeps*, potentially secrete inorganic nutrients and small amounts of organic nutrients (incipient histotrophy; Cotton et al., 2015; Hamlett et al., 2005; Paiva et al., 2012). Morphological evidence for maternal nutrient contributions during pregnancy is provided by the presence of mucous secretions or uterine secretory cells (Hamlett et al., 2005; Paiva et al., 2012; Storrie et al., 2009). The cuboidal epithelial cells of the uterine ridges of pregnant *O. ornatus* contain cytoplasmic PAS-positive material, and apical Alcian blue-positive material, which suggests the presence of neutral and acidic mucosubstances. It is possible that these mucosubstances are involved in providing *O. ornatus* embryos with maternal nutrients during pregnancy. It is not clear, however, if the uterus is responsible for secreting these mucosubstances during pregnancy because we did not observe any uterine secretory glands or cells in *O. ornatus*. Additionally, neutral and acidic mucosubstances in the uterus of non-pregnant *O. ornatus* and pregnant *O. ornatus* suggests that these mucosubstances may not be specific to pregnancy. Regardless of whether the mother is responsible for secreting mucosubstances, the tight apposition of the Alcian blue stain to the luminal surface of the cuboidal epithelial cells of pregnant *O. ornatus* indicates that there is an acidic mucus layer covering the uterine epithelium. This mucous layer could be involved in lubrication to prevent individual uterine villi from sticking together, or to protect the thinned uterine tissue of pregnant *O. ornatus* from abrasion by developing embryos (Bouchet, Baouendi, Capapé, & Chadli, 1982; Ellis & Otway, 2011; Hamlett et al., 2005). Protection of the uterus from abrasion by embryos may be particularly important when *O. ornatus* embryos form dermal denticles during pregnancy (Huveneers et al., 2011). Uterine flushing must occur during pregnancy in angelsharks (Squatinae) because leeches have been reported on developing embryos (Sunye & Vooren, 1997). Hence, the mucous on the surface of the uterine lining of pregnant *O. ornatus* may also protect the mother from infections by parasites or other pathogens that are introduced during uterine flushing.

There is an increase in inorganic matter content between the uterine eggs and neonates of *O. ornatus*, which suggests that inorganic nutrients are provided to developing embryos from nonyolk sources (Huveneers et al., 2011). Inorganic ions including calcium, magnesium, and potassium increase in the uterine fluid, and are at the same concentration as the external seawater when uterine flushing begins during pregnancy (Ellis & Otway, 2011). At the time uterine flushing begins, embryos break out of their egg capsules (Ellis & Otway, 2011). Hence, inorganic nutrients could be obtained by embryos from the

external seawater rather than by uterine secretions. Molecular techniques and ultrastructural studies using electron microscopy are required to determine if the uterine epithelium of pregnant *O. ornatus* is potentially involved in synthesis and secretion of mucous or nutrients during pregnancy.

5 | CONCLUSION

The major histological changes associated with pregnancy in *O. ornatus* suggest that the uterus may be specialized for respiratory gas exchange, waste removal, and transfer of water and minerals, as predicted by our hypothesis. Passive diffusion of respiratory gases is likely facilitated by the formation of vascularized uterine villi, while the cuboidal cells of the uterine ridges may be involved in active transport of ions for osmoregulation, waste removal and water transfer. Future research should use molecular techniques to test the physiological hypotheses raised by our results. Uterine flushing during pregnancy in *O. ornatus* likely also facilitates embryonic respiration, waste removal and inorganic nutrient transfer (Ellis & Otway, 2011). The process of flushing the uterus with the external seawater may expose maternal and fetal tissues to bacteria and parasites. Our results show that when uterine flushing occurs during pregnancy, thin uterine tissues separate large maternal blood vessels from the uterine seawater environment. Hence, pregnant *O. ornatus* females may be at risk of infection during uterine flushing. The acidic mucous layer in the uterine epithelium of *O. ornatus* potentially has a role in protecting pregnant females from pathogens. Future research should determine if this acidic mucous layer has antimicrobial properties, and if the mucous layer occurs on the luminal surface of the uterine epithelium of other sharks that flush their uterus with the external seawater during pregnancy. If an antimicrobial mucous layer is common to all sharks that rely on uterine flushing during pregnancy, this would suggest that the mucous layer is required to protect the pregnant female from infection. Additionally, comparing our results to the uterine changes during gravidity in closely related oviparous carpet sharks (Orectolobiformes) would reveal if this mucous layer is specific to viviparity.

ACKNOWLEDGMENTS

The authors thank Debbie Pepperall for tissue processing and preparing the histological slides used in this study. The authors acknowledge the facilities and technical assistance at the Bosch Institute at the University of Sydney. This research was supported by Australian Research Council Discovery Project Grant DP180103370 to Camilla M. Whittington, Michael B. Thompson, Christopher R. Murphy, and Colin A. Simpfendorfer, and a L'Oreal-UNESCO for Women in Science Fellowship to Camilla M. Whittington. Alice L. Buddle is supported by an Australian Research Training Program Scholarship and the Joyce W Vickery Scientific Research Fund.

CONFLICT OF INTEREST

The authors have no conflict of interest to declare.

DATA AVAILABILITY STATEMENT

The data that support the findings of this study are available from the corresponding author upon reasonable request.

ORCID

Camilla M. Whittington  <https://orcid.org/0000-0001-5765-9699>

REFERENCES

- Blackburn, D. G. (2015). Evolution of vertebrate viviparity and specializations for fetal nutrition: A quantitative and qualitative analysis. *Journal of Morphology*, 276, 961–990.
- Blackburn, D. G., Gavelis, G. S., Anderson, K. E., Johnson, A. R., & Dunlap, K. D. (2010). Placental specializations of the mountain spiny lizard *Sceloporus jarrovi*. *Journal of Morphology*, 271(10), 1153–1175.
- Bouchet, C., Baouendi, A., Capapé, C., & Chadli, A. (1982). Mise en évidence d'une sécrétion dans l'utérus gravide à terme d'un requin-chargin *Centrophorus granulosus* (Schneider 1801) (Pisces, Squalidae). *Archives de l'Institut Pasteur de Tunis*, 53, 577–586.
- Braccini, J. M., Hamlett, W. C., Gillanders, B. M., & Walker, T. I. (2007). Embryo development and maternal-embryo nutritional relationships of piked spurdog (*Squalus megalops*). *Marine Biology*, 150, 727–737.
- Buddle, A. L., Van Dyke, J. U., Thompson, M. B., Simpfendorfer, C. A., & Whittington, C. M. (2018). Evolution of placental trophism: Using viviparous sharks as a model to understand vertebrate placental evolution. *Marine and Freshwater Research*, 70, 908–924.
- Compagno, L., Dando, M., & Fowler, S. (2005). *Sharks of the World*. Princeton, NJ: Princeton University Press.
- Cotton, C. F., Grubbs, R. D., Dyb, J. E., Fossen, I., & Musick, J. A. (2015). Reproduction and embryonic development in two species of squaliform sharks, *Centrophorus granulosus* and *Etmopterus princeps*: Evidence of matrotrophy? *Deep-Sea Research Part II-Topical Studies in Oceanography*, 115, 41–54.
- Ellis, M. T., & Otway, N. M. (2011). Uterine fluid composition of the dwarf ornate wobbegong shark (*Orectolobus ornatus*) during gestation. *Marine and Freshwater Research*, 62, 576–582.
- Flügel, C., & Lutjen-Drecoll, E. (1991). Distribution of carbonic anhydrase in the uterus of late-term pregnant spiny dogfish (*Squalus acanthias*). *Journal of Experimental Biology* 158, 531–537.
- Girard, M., & Du Buit, M. H. (1999). Reproductive biology of two deep-water sharks from the British Isles, *Centroscymnus coelolepis* and *Centrophorus squamosus* (Chondrichthyes: Squalidae). *Journal of the Marine Biological Association of the United Kingdom*, 79, 923–931.
- Hamlett, W. C., & Hysell, M. K. (1998). Uterine specializations in elasmobranchs. *Journal of Experimental Zoology Part A: Ecological Genetics and Physiology*, 282, 438–459.
- Hamlett, W. C., Kormanik, G., Storrie, M., Stevens, B., & Walker, T. I. (2005). Chondrichthyan parity, lecithotrophy and matrotrophy. In W. C. Hamlett (Ed.), *Reproductive biology and phylogeny of Chondrichthyes: Sharks, Batoids and chimeras* (pp. 395–434). Enfield, NH, USA: Science Publishers.
- Hamlett, W. C., Musick, J. A., Hysell, C. K., & Sever, D. M. (2002). Uterine epithelial-sperm interaction, endometrial cycle and sperm storage in the terminal zone of the oviducal gland in the placental smoothhound, *Mustelus canis*. *Journal of Experimental Zoology Part A: Ecological Genetics and Physiology*, 292, 129–144.
- Huveneers, C., Otway, N. M., Harcourt, R. G., & Ellis, M. (2011). Quantification of the maternal-embryonic nutritional relationship of elasmobranchs: Case study of wobbegong sharks (genus *Orectolobus*). *Journal of Fish Biology*, 78(5), 1375–1389.
- Huveneers, C., Walker, T. I., Otway, N. M., & Harcourt, R. G. (2007). Reproductive synchrony of three sympatric species of wobbegong shark (genus *Orectolobus*) in New South Wales, Australia: Reproductive parameter estimates necessary for population modelling. *Marine and Freshwater Research*, 58, 765–777.
- Jollie, W. P., & Jollie, L. G. (1967). Electron microscopic observations on accommodations to pregnancy in the uterus of the spiny dogfish, *Squalus acanthias*. *Journal of Ultrastructure Research*, 20, 161–178.
- Kiernan, J. (2015). *Histological and histochemical methods: Theory and practice* (5th ed.). London: Arnold.
- Kormanik, G. A. (1988). Time course of the establishment of uterine seawater conditions in late-term pregnant spiny dogfish (*Squalus acanthias*). *Journal of Experimental Biology*, 137, 443–456.
- Kormanik, G. A. (1993). Ionic and osmotic environment of developing elasmobranch embryos. *Environmental Biology of Fishes*, 38, 233–240.
- Moura, T., Nunes, C., Bandarra, N., Serrano Gordo, L., & Figueiredo, I. (2011). Reproductive strategy and population structure of *Centroscymnus coelolepis*. *Marine Biology*, 158, 401–412.
- Naylor, G. J., Caira, J. N., Jensen, K., Rosana, K. A., Straube, N., & Lanker, C. (2012). Elasmobranch phylogeny: A mitochondrial estimate based on 595 species. In J. C. Carrier, J. A. Musick, & M. R. Heithaus (Eds.), *The biology of sharks and their relatives* (pp. 31–56). Boca Raton, FL: CRC Press.
- Needham, J. (1942). *Biochemistry and morphogenesis*. Cambridge: Cambridge University Press.
- Otake, T. (1990). Classification of reproductive modes in sharks with comments on female reproductive tissues and structures. In L. Pratt, S. H. Gruber, and T. Taniuchi, (eds), *Elasmobranchs as living resources: advances in the biology, ecology, systematics, and the status of the fisheries*. (pp. 111–130). NOAA Technical Report. 90.
- Otway, N. M., & Ellis, M. T. (2012). Construction and test of an artificial uterus for *ex situ* development of shark embryos. *Zoo Biology*, 31, 197–205.
- Paiva, R. B., Neves, A., Sequeira, V., Nunes, M. L., Gordo, L. S., & Bandarra, N. (2012). Reproductive strategy of the female deep-water shark birdbeak dogfish, *Deania calcea*: Lecithotrophy or matrotrophy? *Journal of the Marine Biological Association of the United Kingdom*, 92, 387–394.
- Ranzi, S. (1934). Le basi fisio-morfologiche dello sviluppo embrionale dei Selaci Parte II e III. *Pubblicazioni della Stazione Zoologica di Napoli*, 13, 133–437.
- Stevens, B. (2002). *Uterine and oviducal mechanisms for gestation in the common sawshark, Pristiophorus cirratus*. Bachelor of science (honours) thesis. Melbourne, Australia: University of Melbourne.
- Storrie, M. T., Walker, T. I., Laurenson, L. J., & Hamlett, W. C. (2008). Microscopic organization of the sperm storage tubules in the oviducal gland of the female gummy shark (*Mustelus antarcticus*), with observations on sperm distribution and storage. *Journal of Morphology*, 269, 1308–1324.
- Storrie, M. T., Walker, T. I., Laurenson, L. J., & Hamlett, W. C. (2009). Gestational morphogenesis of the uterine epithelium of the gummy shark (*Mustelus antarcticus*). *Journal of Morphology*, 270, 319–336.
- Sunye, P. S., & Vooren, C. M. (1997). On cloacal gestation in angel sharks from southern Brazil. *Journal of Fish Biology*, 50, 86–94.
- Tomita, T., Cotton, C. F., & Toda, M. (2016). Ultrasound and physical models shed light on the respiratory system of embryonic dogfishes. *Zoology*, 199, 141–150.
- Tomita, T., Nozu, R., Nakamura, M., Matsuzaki, S., Miyamoto, K., & Sato, K. (2017). Live-bearing without a placenta: Physical estimation indicates the high oxygen-supplying ability of white shark uterus to the embryo. *Scientific Reports*, 7, 11744.
- Tullis, A., & Peterson, G. (2000). Growth and metabolism in the embryonic white-spotted bamboo shark, *Chiloscyllium plagiosum*: Comparison with embryonic birds and reptiles. *Physiological and Biochemical Zoology*, 73, 271–282.
- Van Dyke, J. U., & Beaupre, S. J. (2011). Bioenergetic components of reproductive efforts in viviparous snakes: Costs of vitellogenesis

- exceed costs of pregnancy. *Comparative Biochemistry and Physiology Part A: Molecular and Integrative Physiology*, 160(4), 504–515.
- Wourms, J. P. (1977). Reproduction and development in chondrichthyan fishes. *American Zoologist*, 17, 379–410.
- Wourms, J. P. (1981). Viviparity: The maternal-fetal relationship in fishes. *American Zoologist*, 21, 473–515.
- Wourms, J. P., Grove, B. D., & Lombardi, J. (1988). The maternal-embryonic relationship in viviparous fishes. *Fish Physiology*, 11, 1–134.
- Wourms, J. P., & Lombardi, J. (1992). Reflections on the evolution of piscine viviparity. *American Zoologist*, 32, 276–293.
- Yano, K. (1995). Reproductive biology of the black dogfish, *Centroscyllium fabricii*, collected from water off Western Greenland.

Journal of Marine Biological Association of the United Kingdom, 75, 285–310.

How to cite this article: Buddle AL, Otway NM, Van Dyke JU, et al. Structural changes to the uterus of the dwarf ornate wobbegong shark (*Orectolobus ornatus*) during pregnancy. *Journal of Morphology*. 2020;1–10. <https://doi.org/10.1002/jmor.21109>